

Before & After Ellman

Amico Yasna Pars (Pr.J.S.Co)

Applications in Dermatology

- Skin incisions / excisions
- Biopsy for pathology
- Lesion removal
 - Skin tags, carcinomas, nevi, flat lesions, warts, verrucae etc



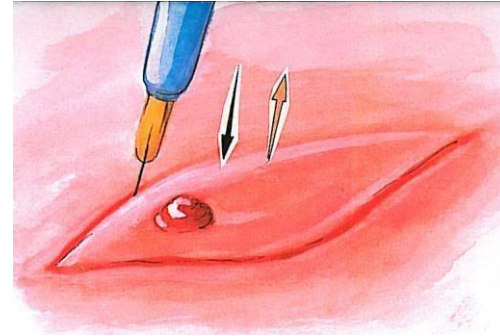

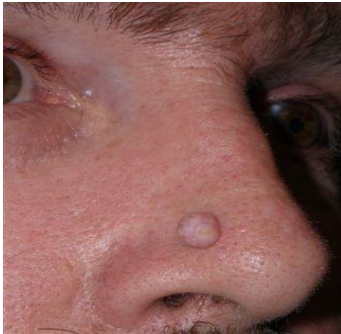

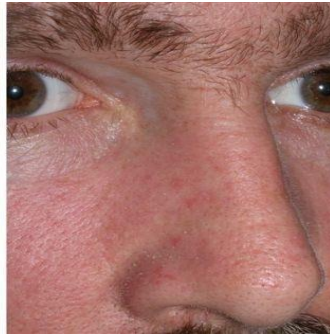

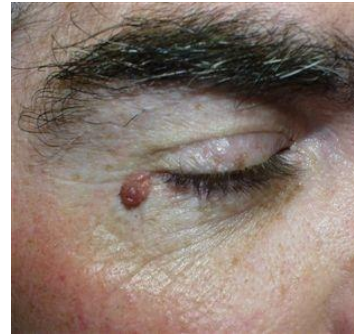

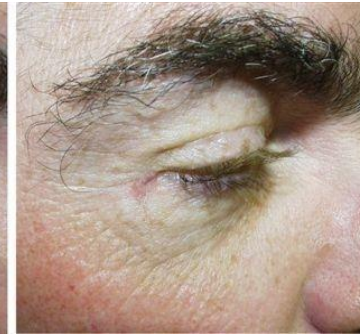

Elliptical Incision/Excision



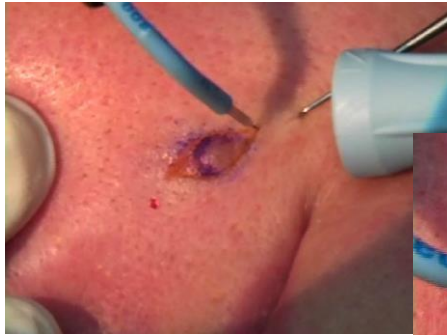

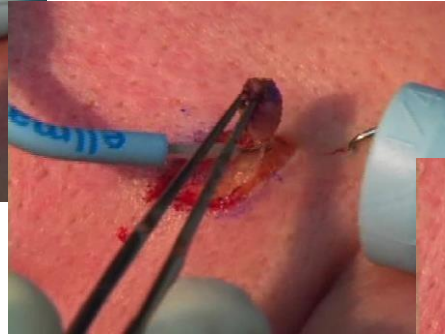

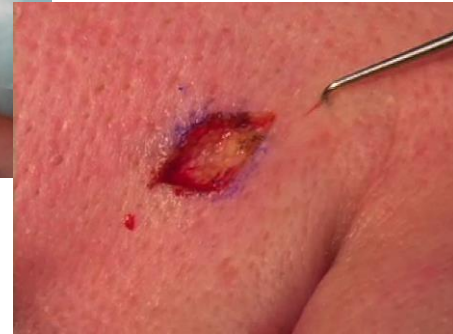

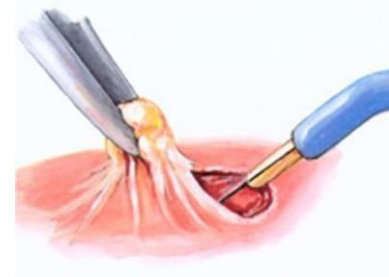

Cosmetic Removal of Skin Lesions



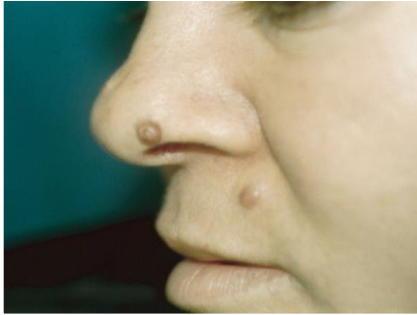

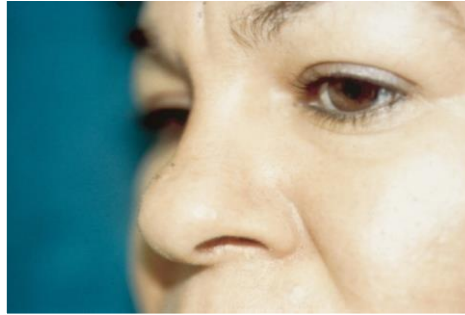

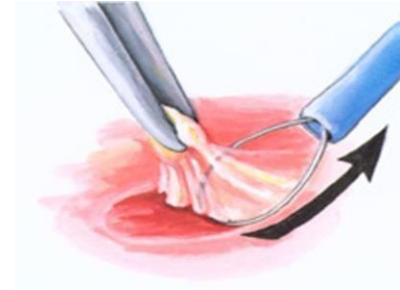

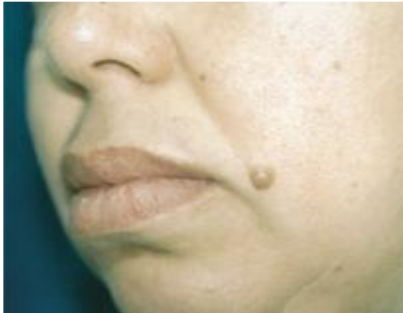

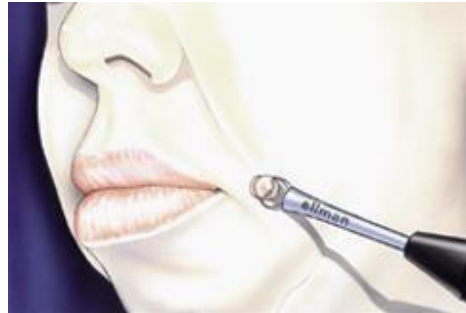

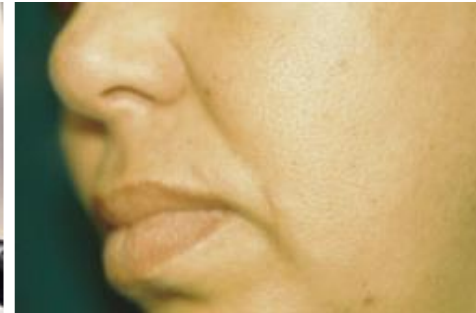

Skin Lesion Removal

Before



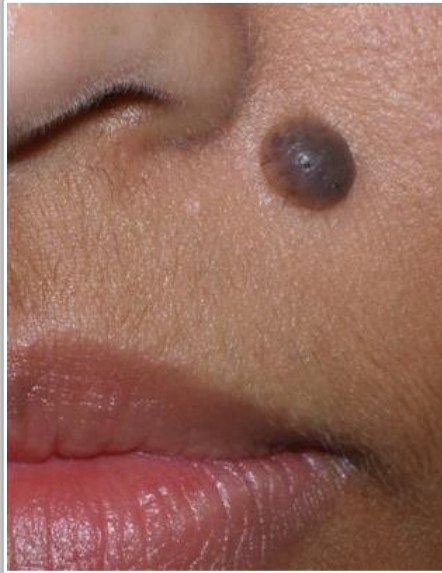

After



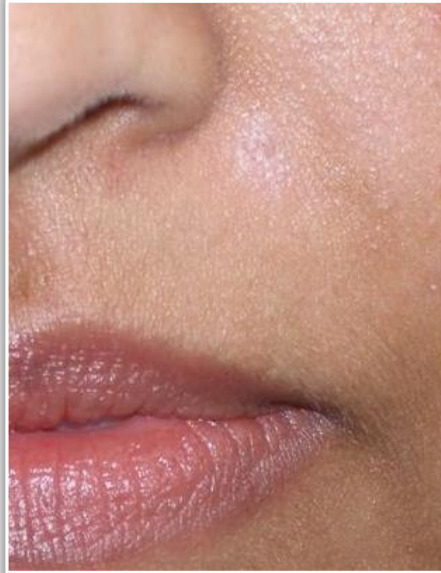

Before



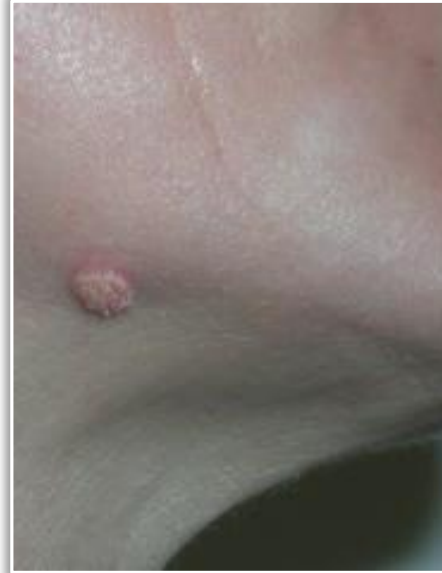

After



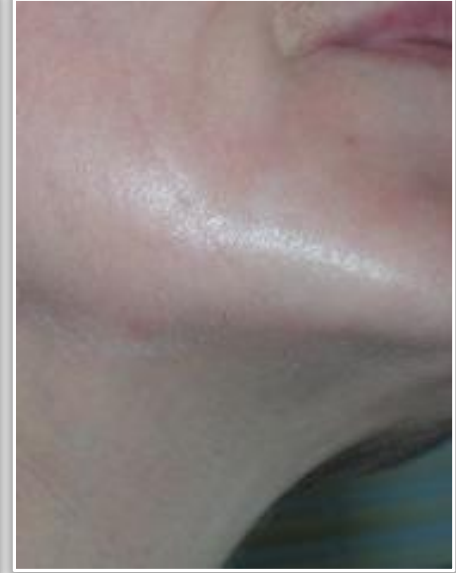

Courtesy of Joe Niamtu III, DMD

Cosmetic Removal of Skin Lesions



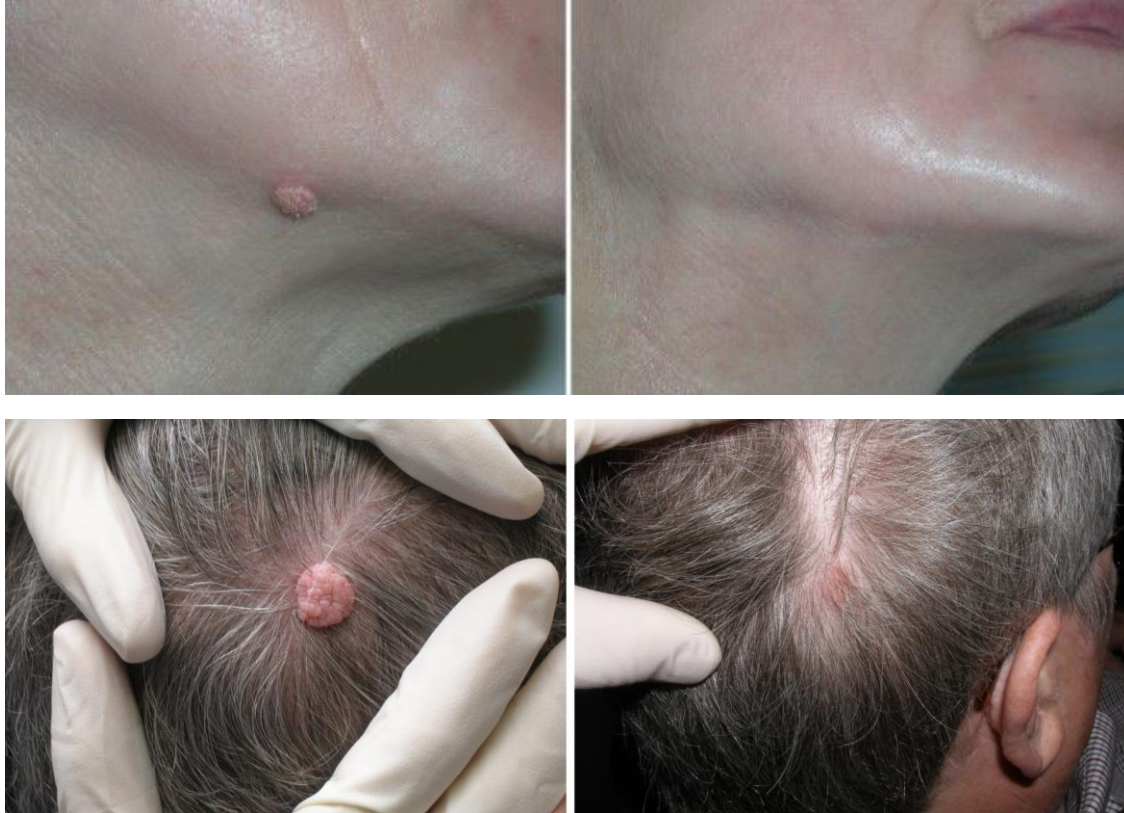

Telangiectasia & Keloids



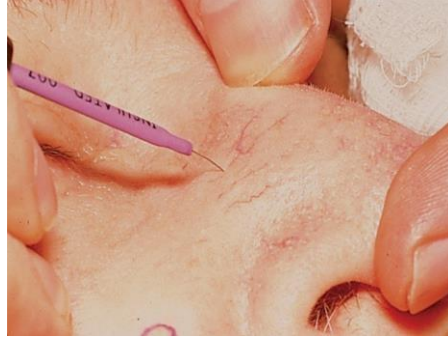

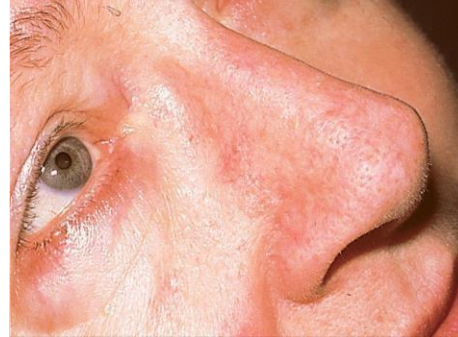

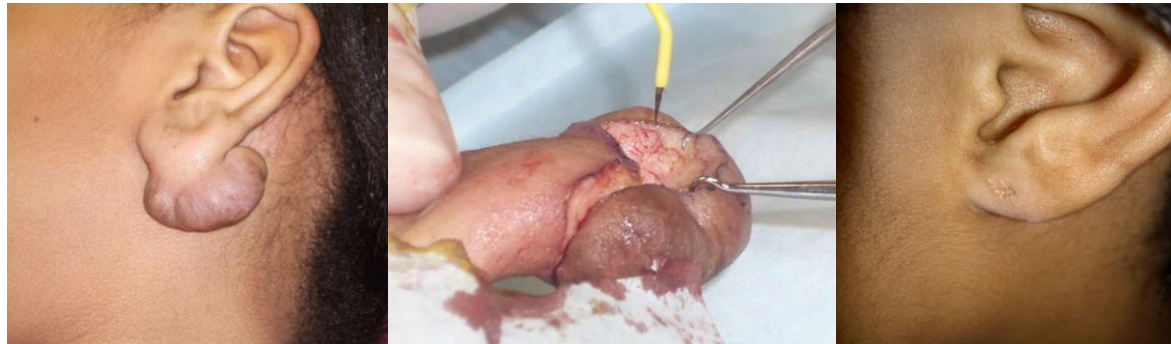

Keloids



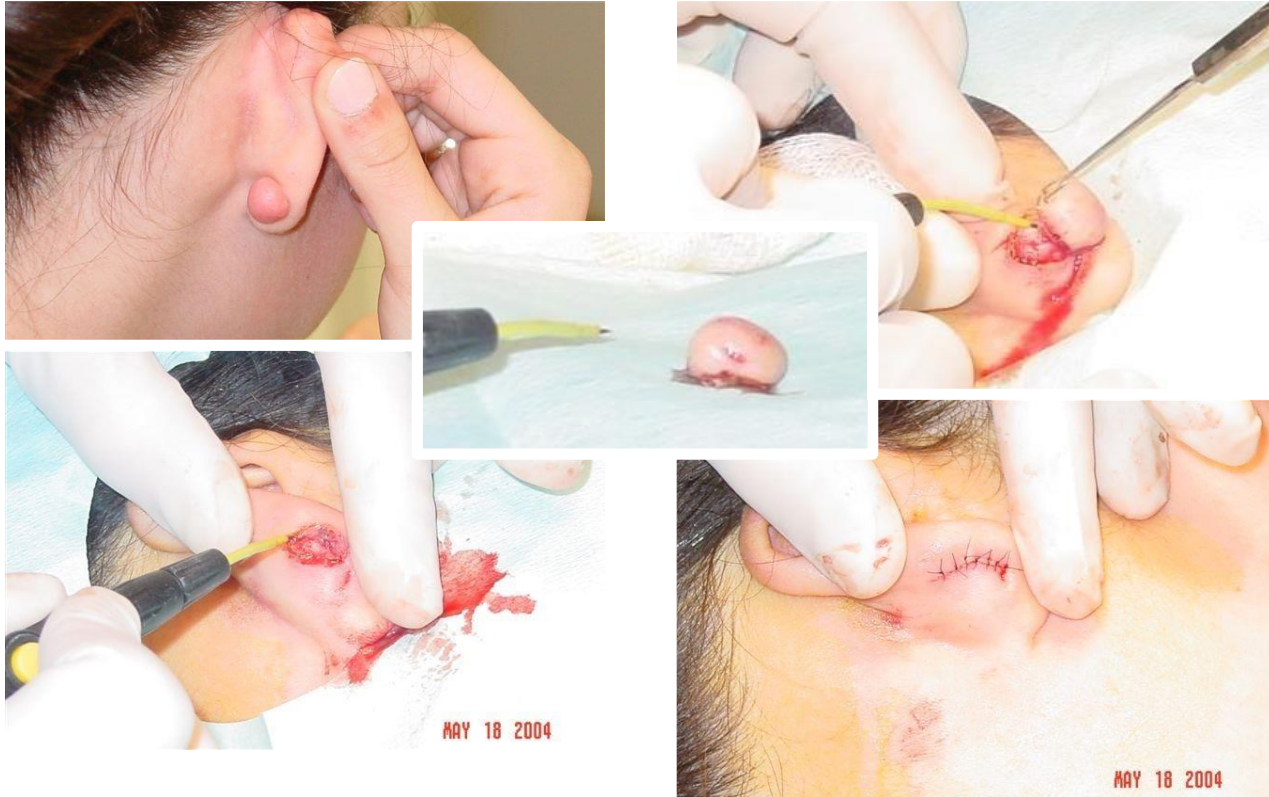

Shaving of Flat Lesions



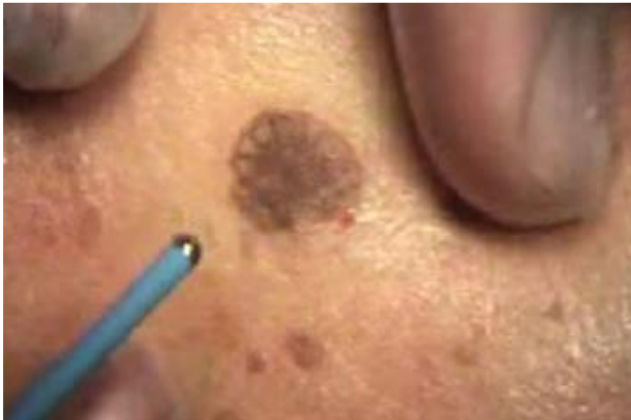

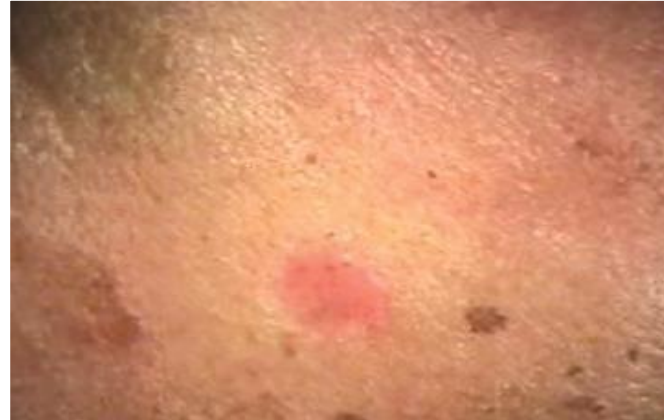

Plantar Warts

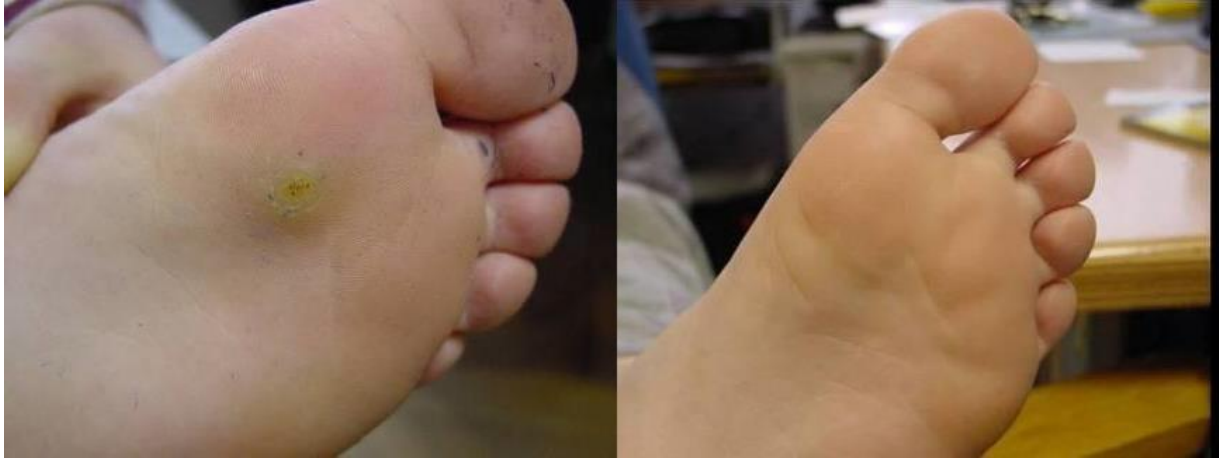

Earlobe Repair



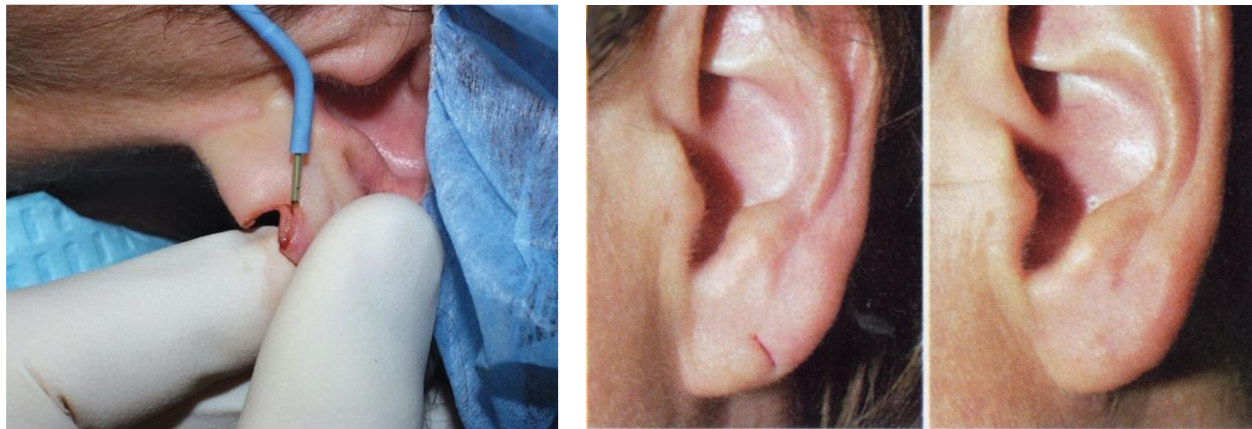

Precise incision without pressure for mobile or fleshy anatomy

Rhinophyma



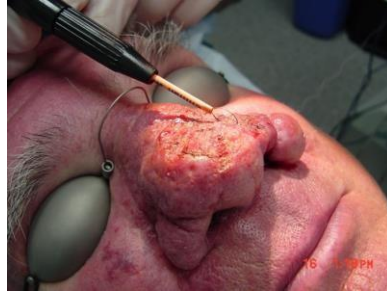

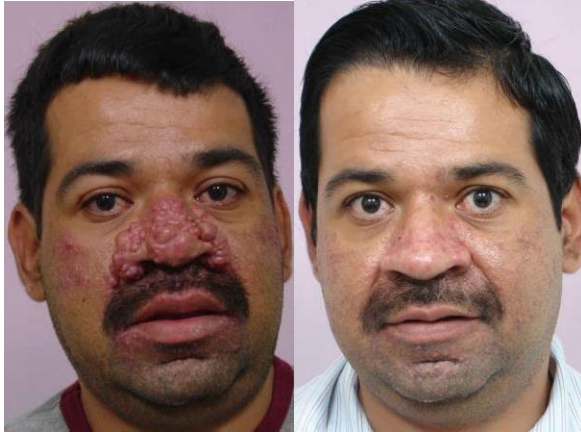

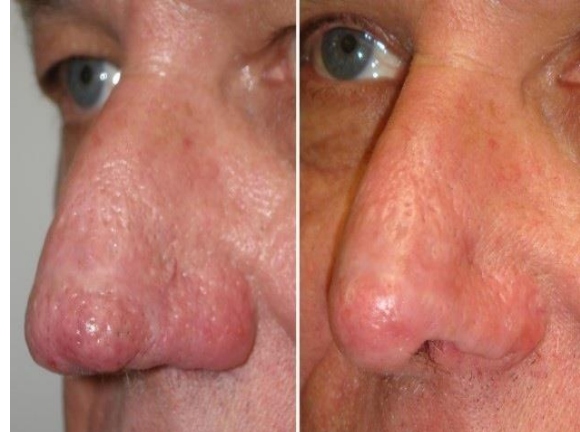

Lid Lesion Removal



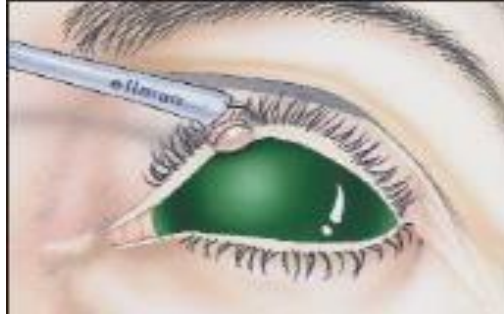

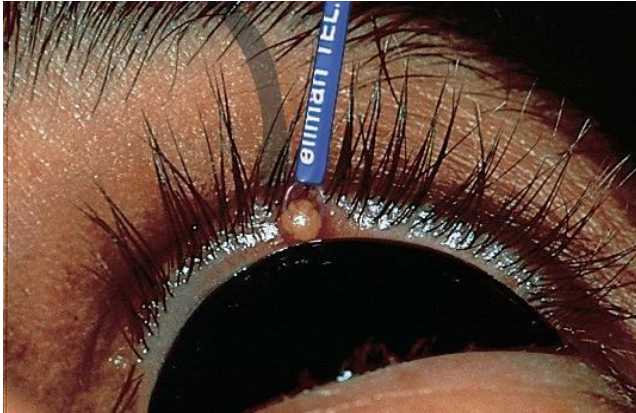

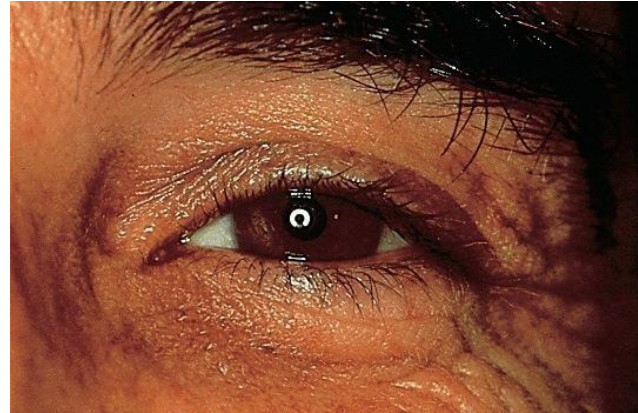

Hair Follicle Epilation for Trichiasis



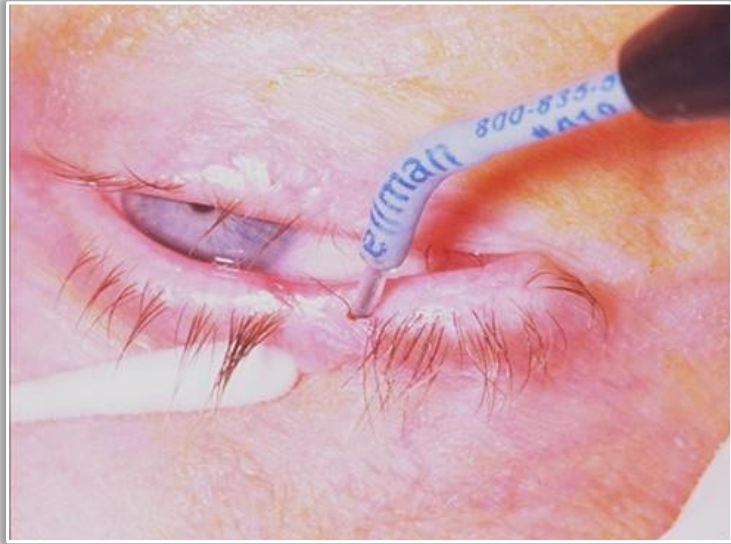

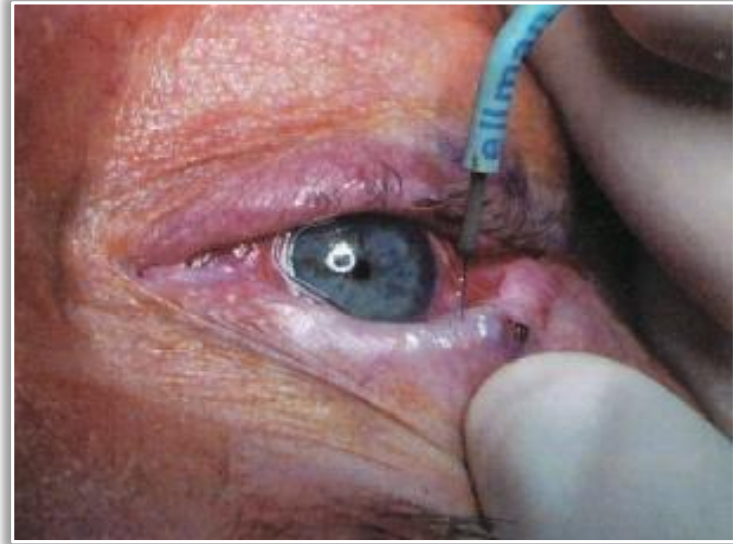

Upper Lid Blepharoplasty



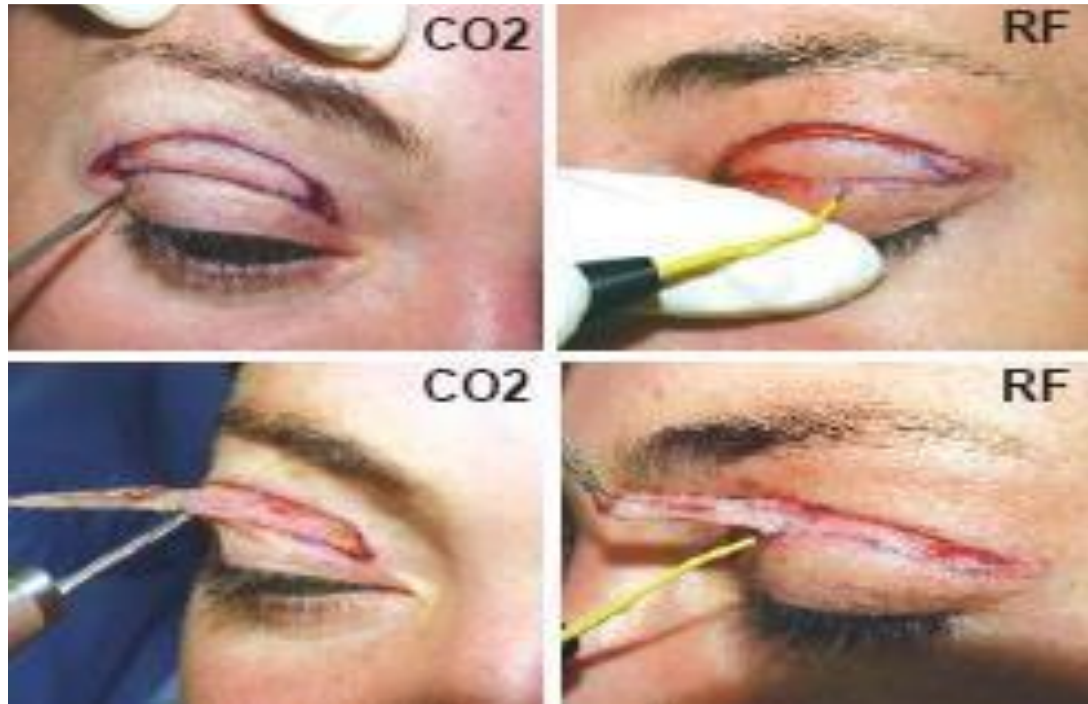

Upper Lid Blepharoplasty

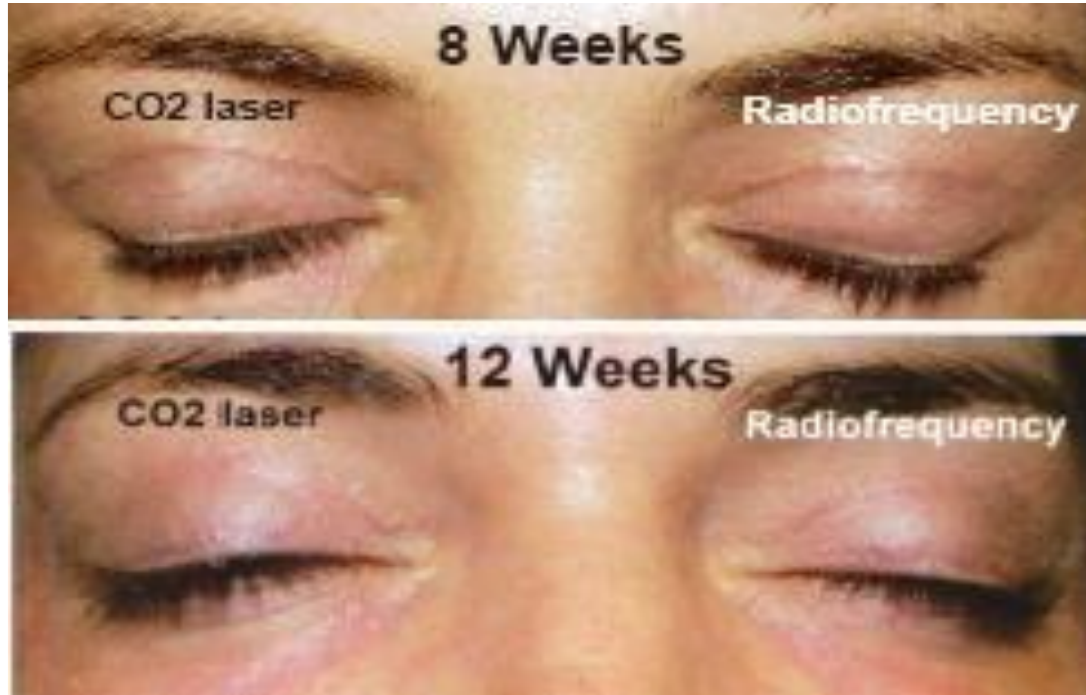

Facelifts



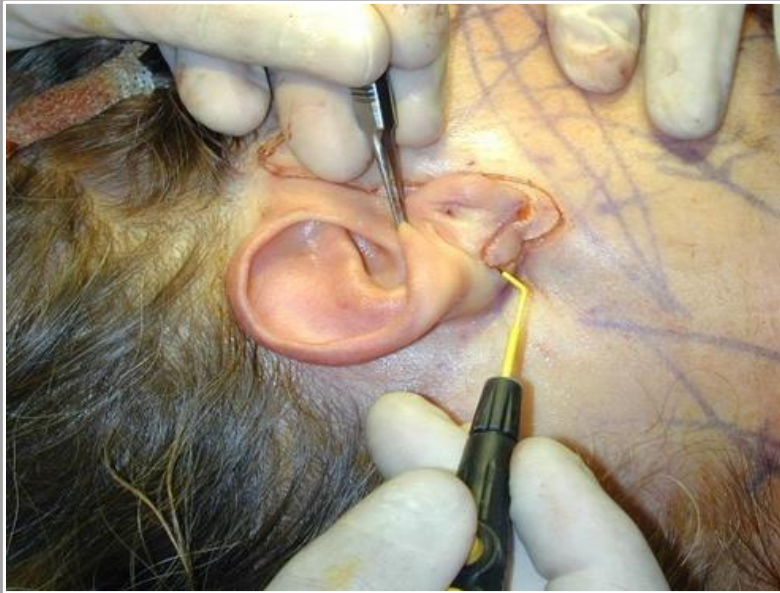

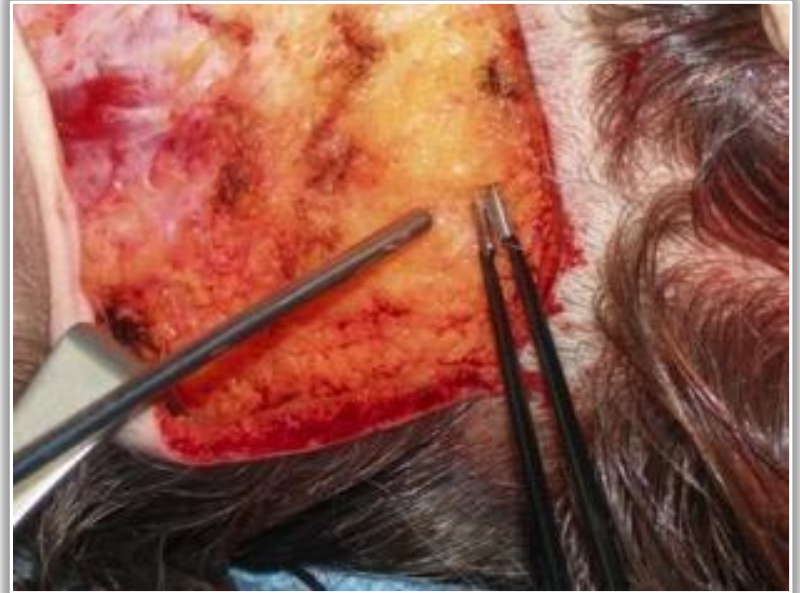

Courtesy of Joe Niamtu III, DMD

Breast Augmentation



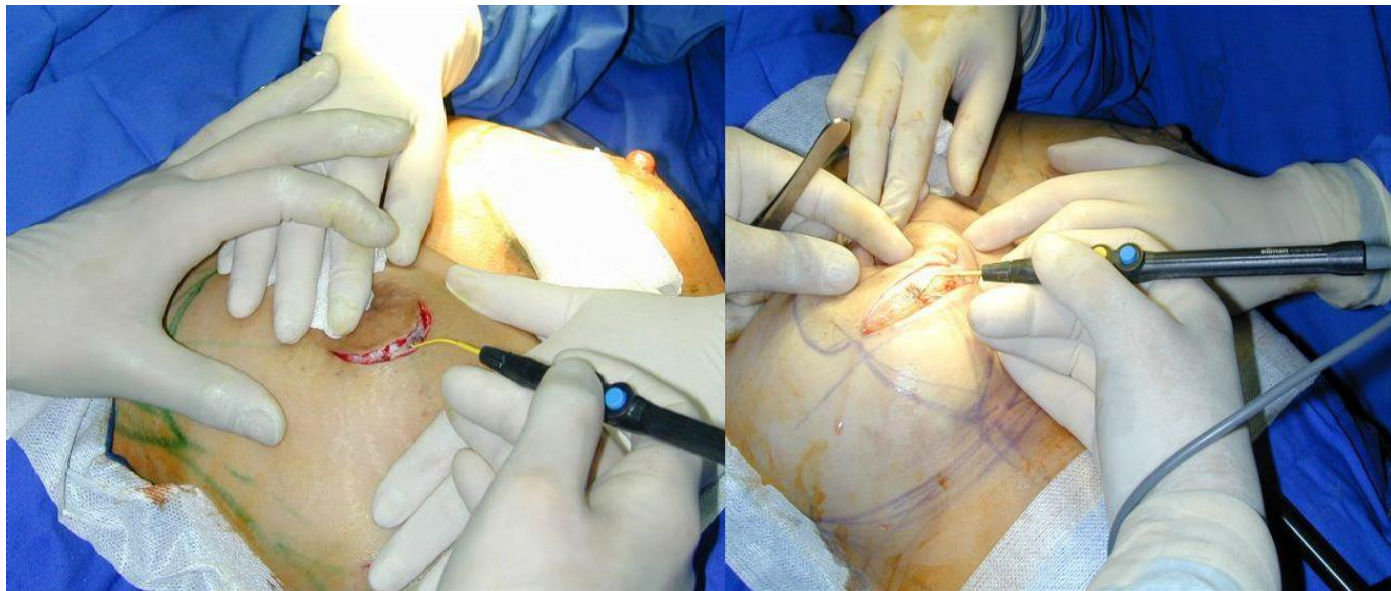

Hemangioma



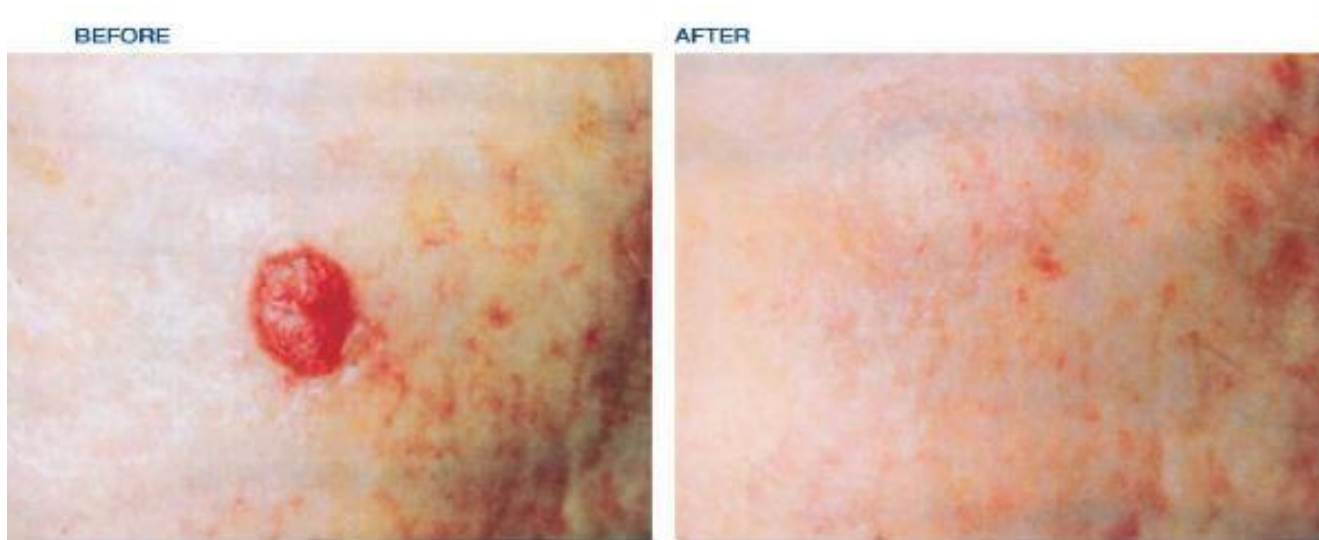

Lip Lesion



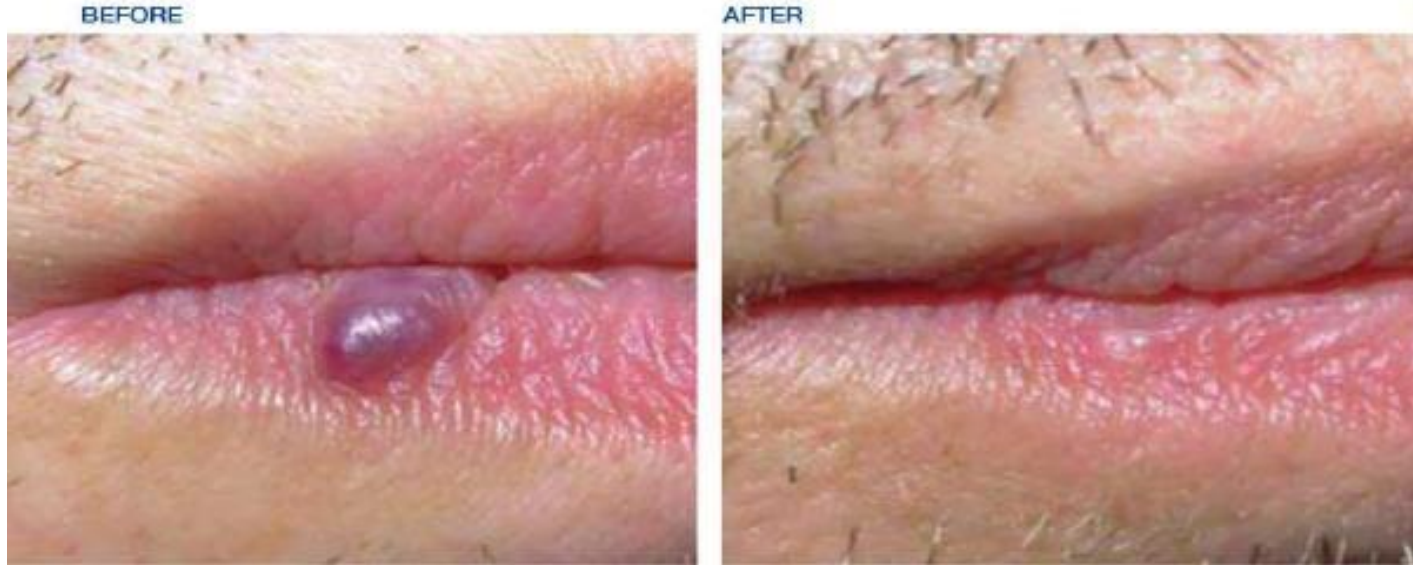

Nevus



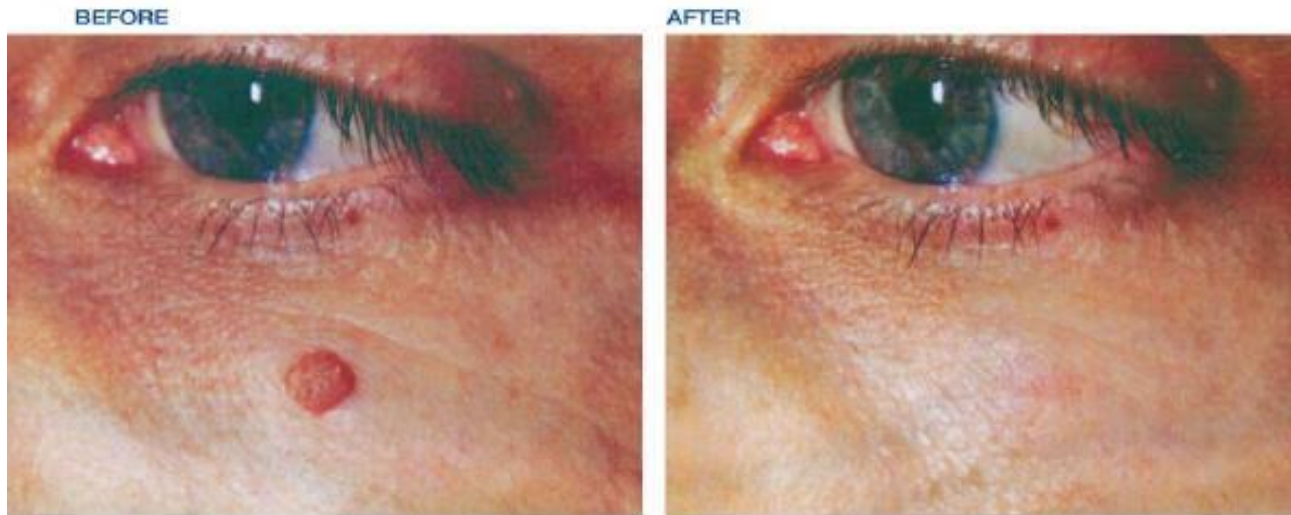

Papilloma & Flat Warts



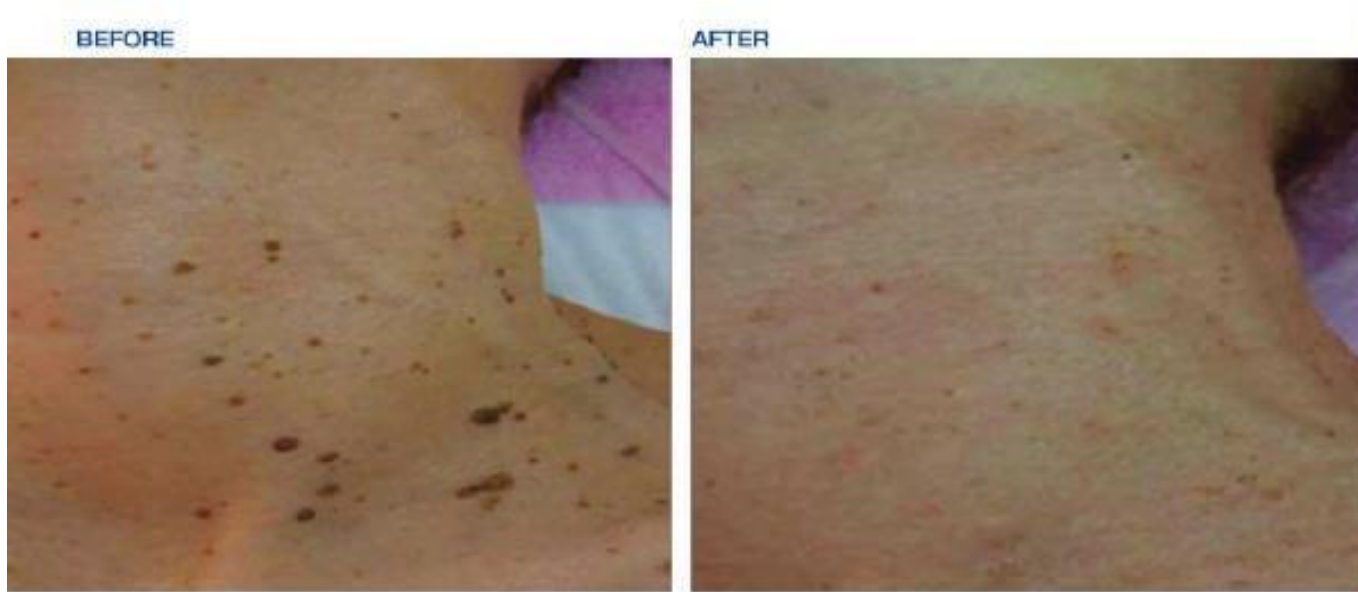

Keratosis

Before



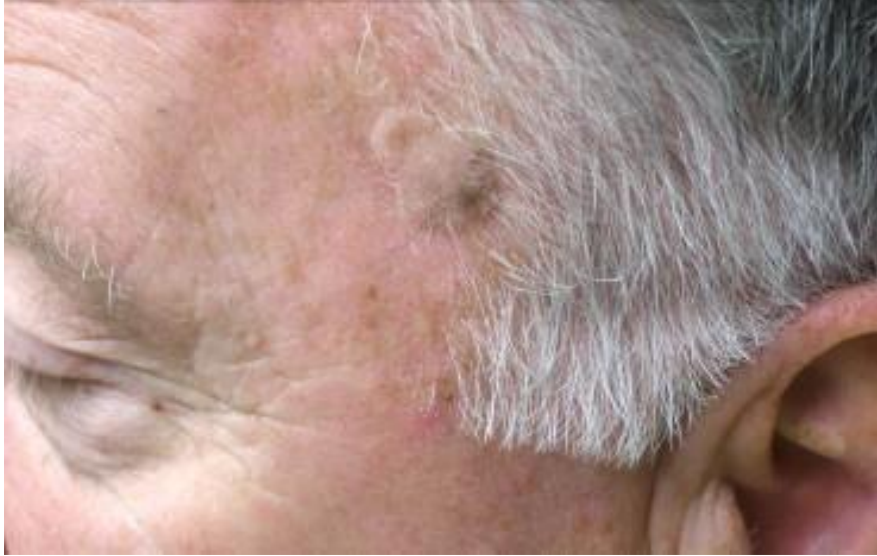

After



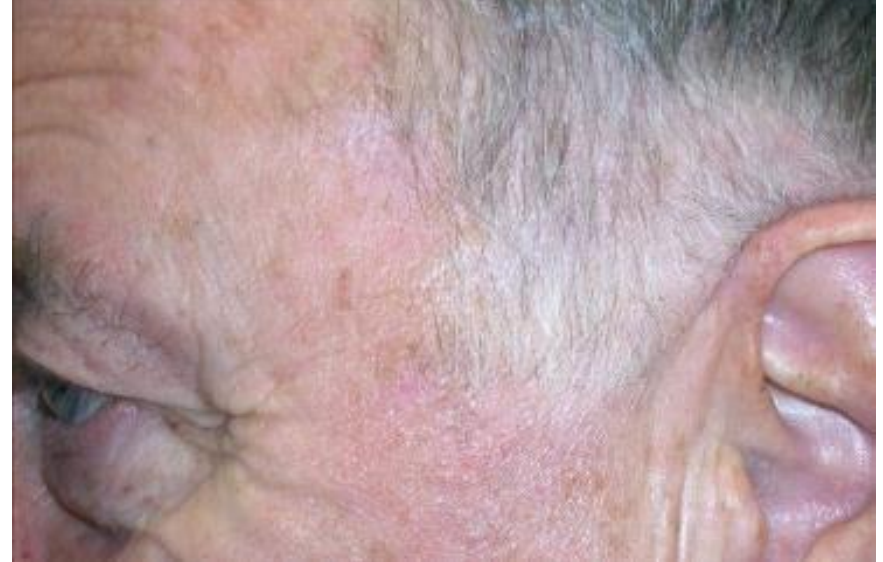

Courtesy of Joe Niamtu III, DMD

Seborrheic Keratosis



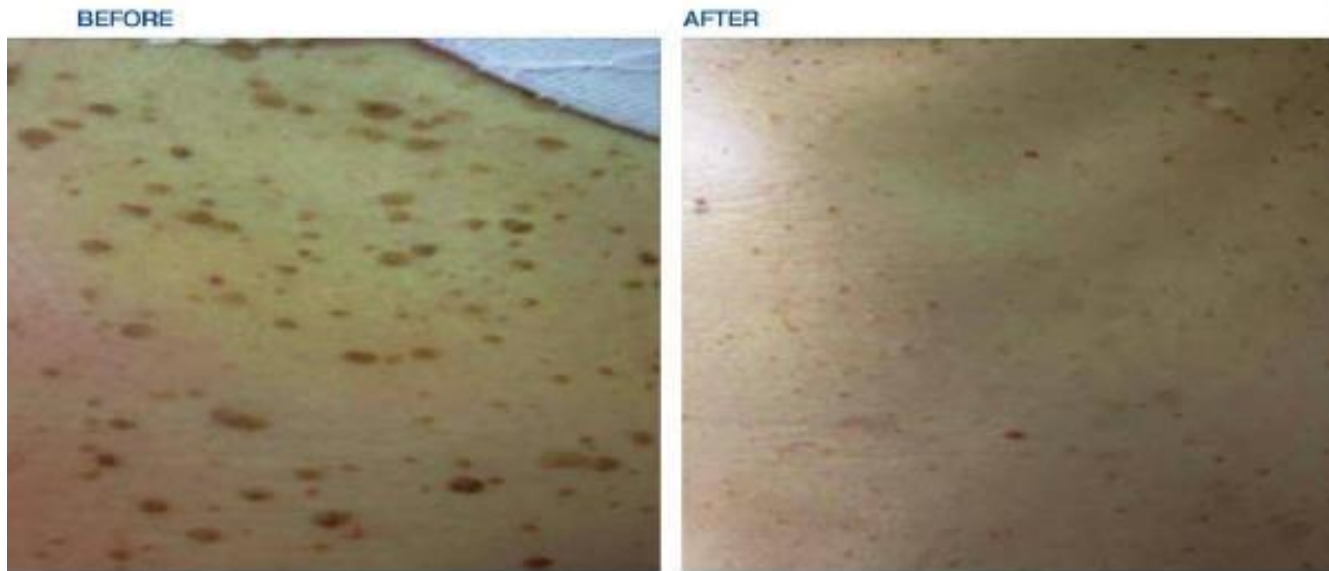

Seborrheic Keratosis



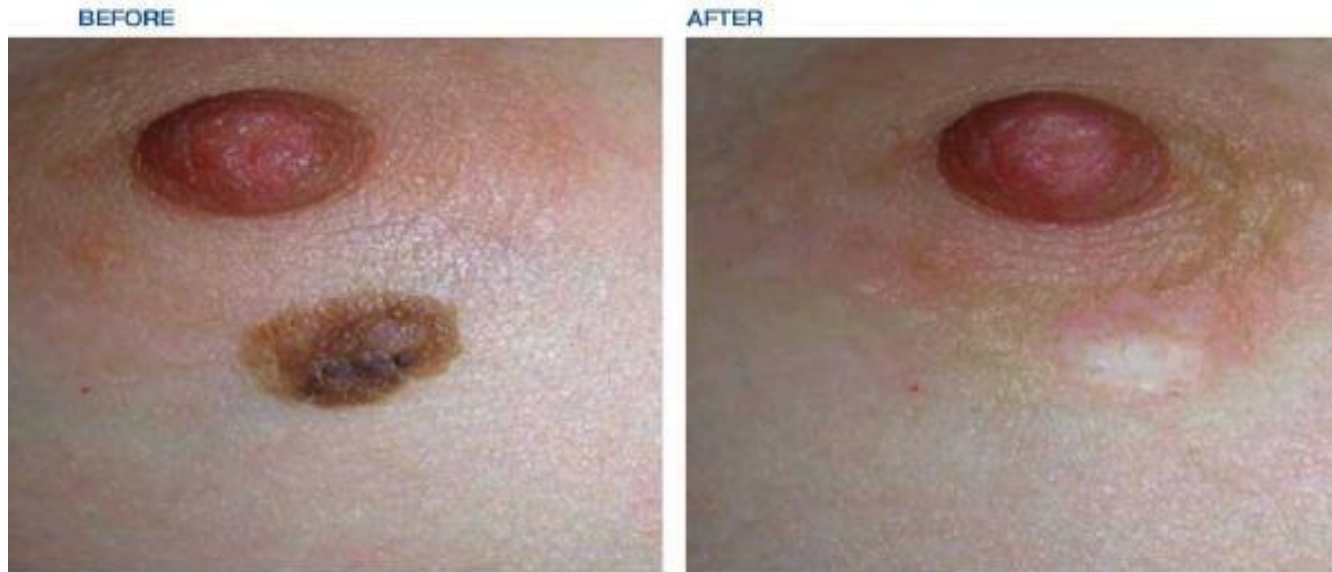

Soft Fibroma



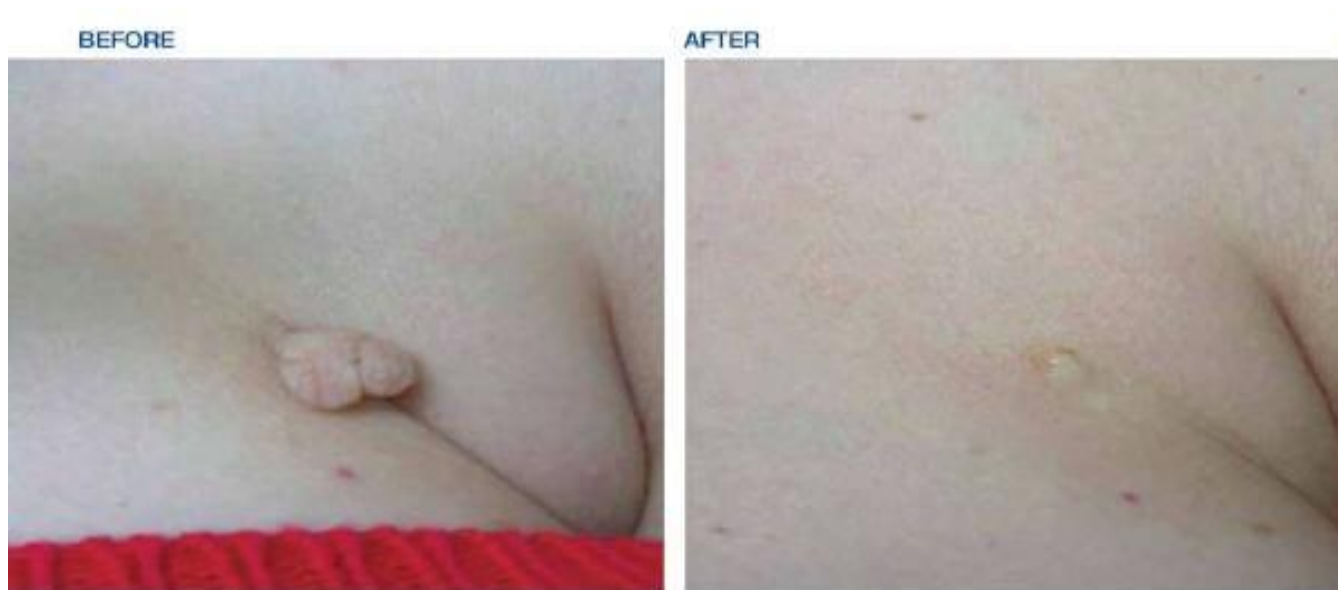

Telangiectasia



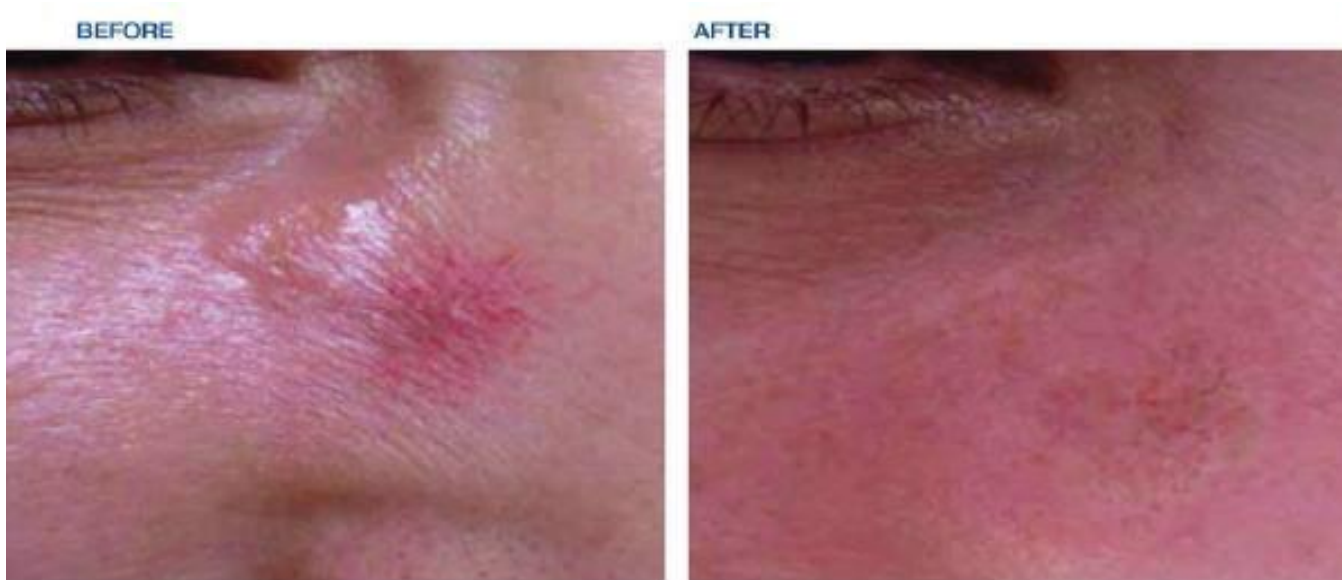

Xanthelasma

