

LOTUS III

2940nm Er:YAG laser

Before & After Photos





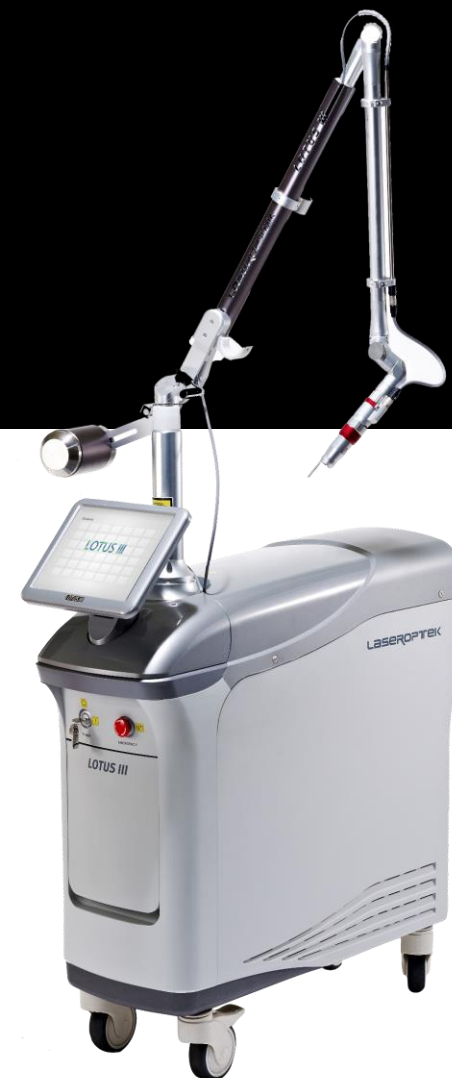

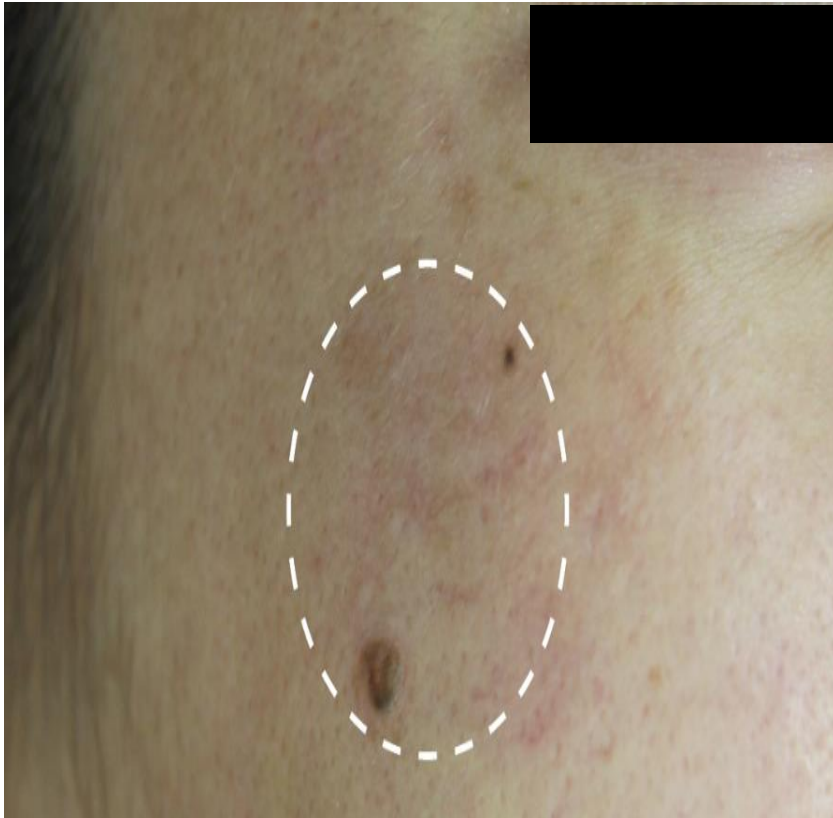

Before

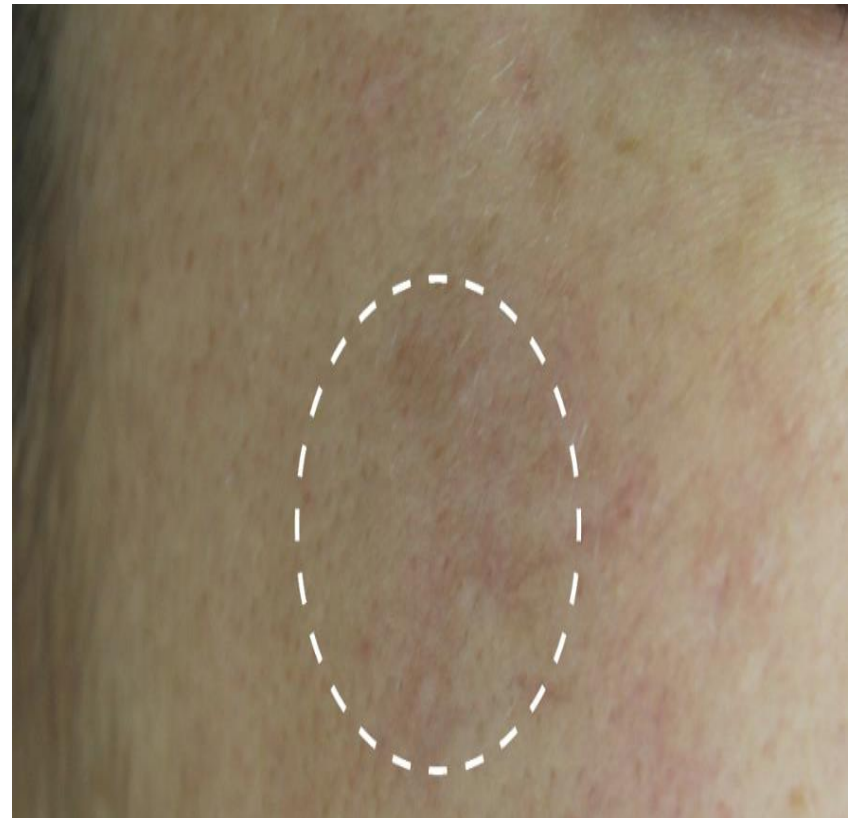

After

Pigmented Lesions
Seborrheic Keratosis



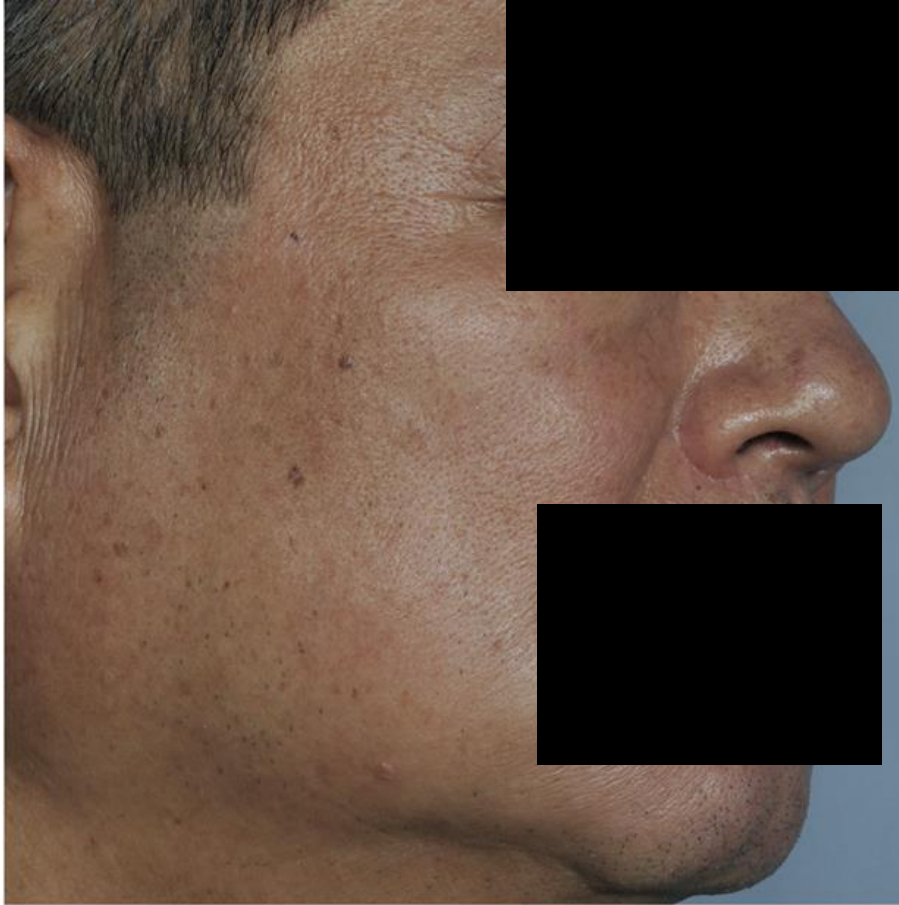

Before



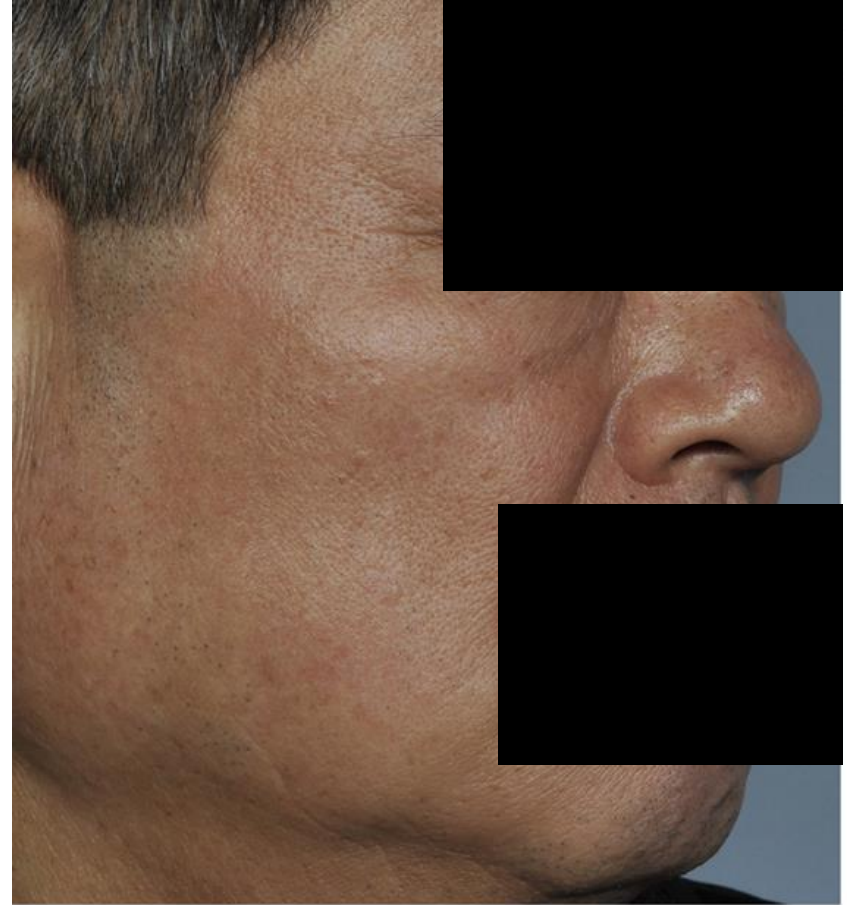

After

Pigmented Lesions Epidermal Nevus



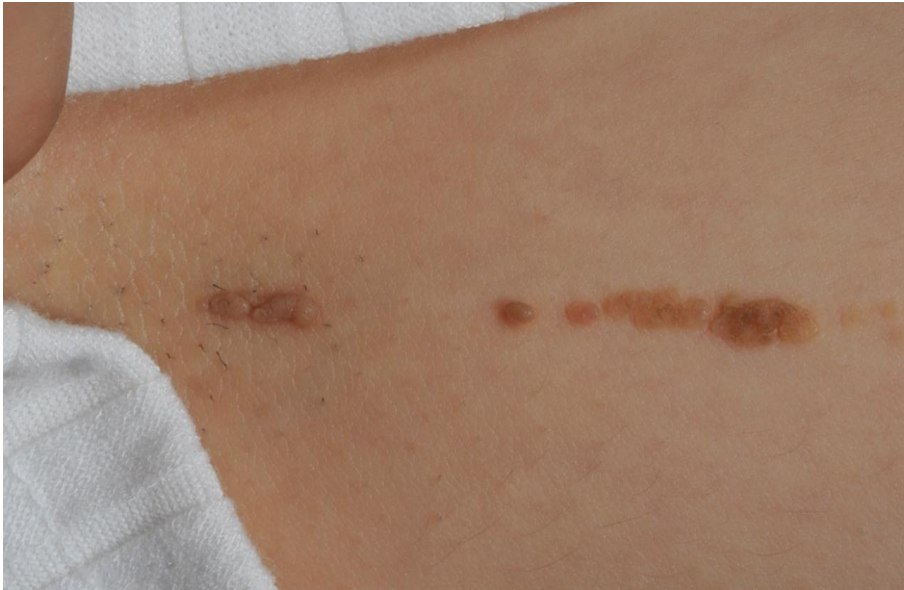

Before



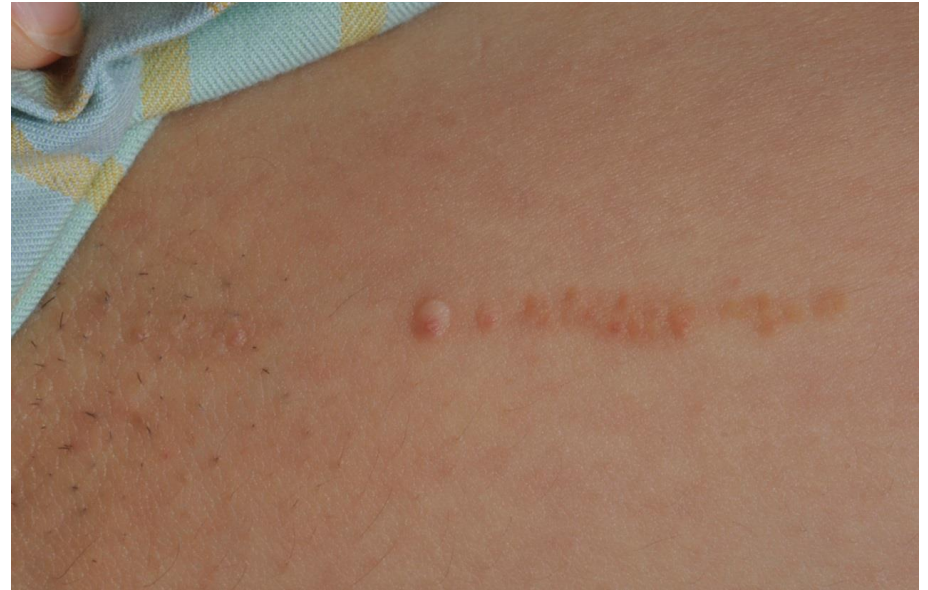

After 1 Tx

Pigmented Lesions Seborrheic Keratosis



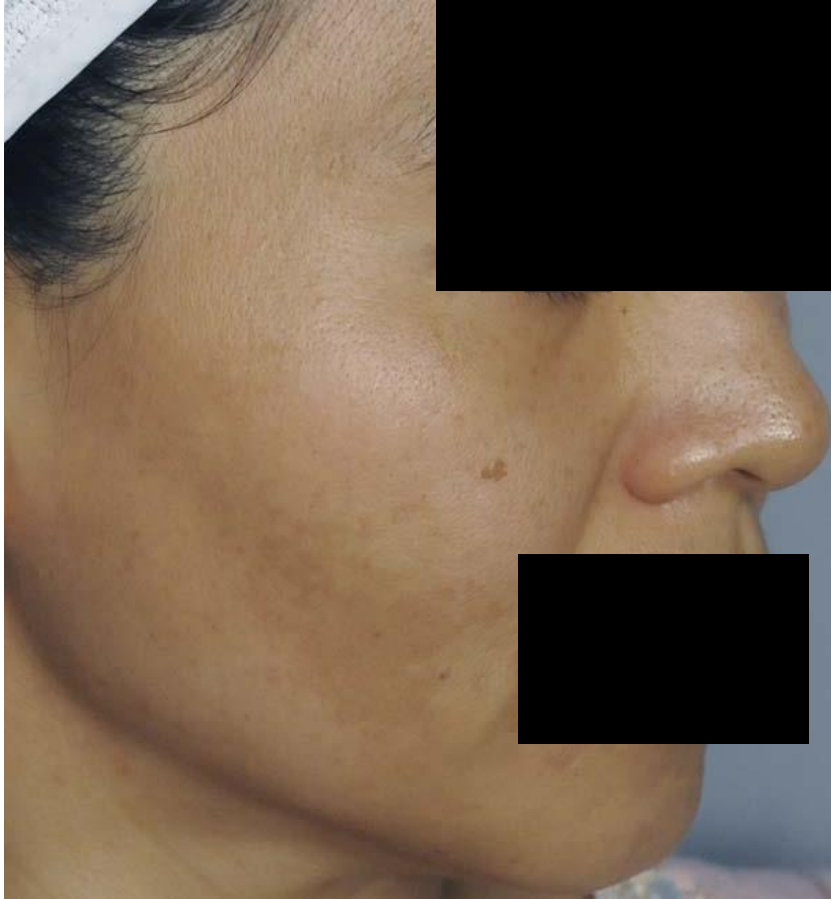

Before



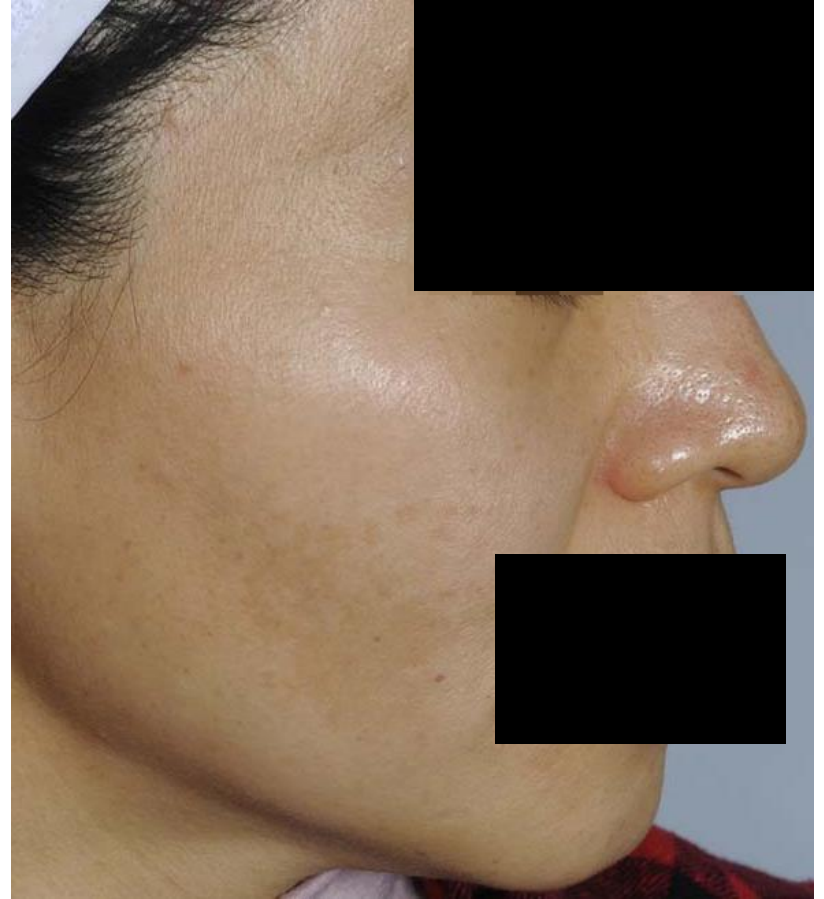

After



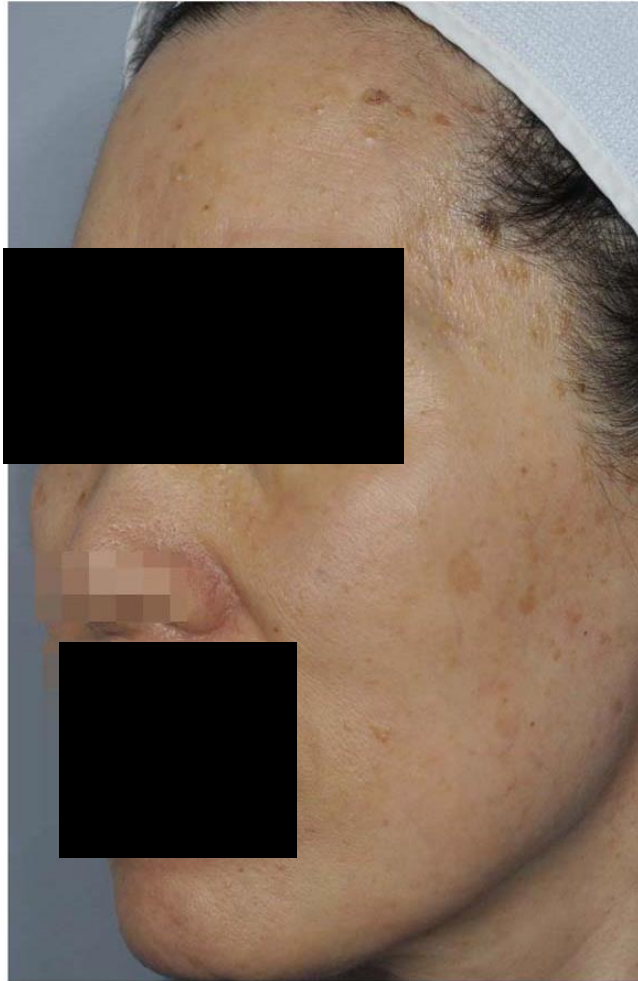

Before



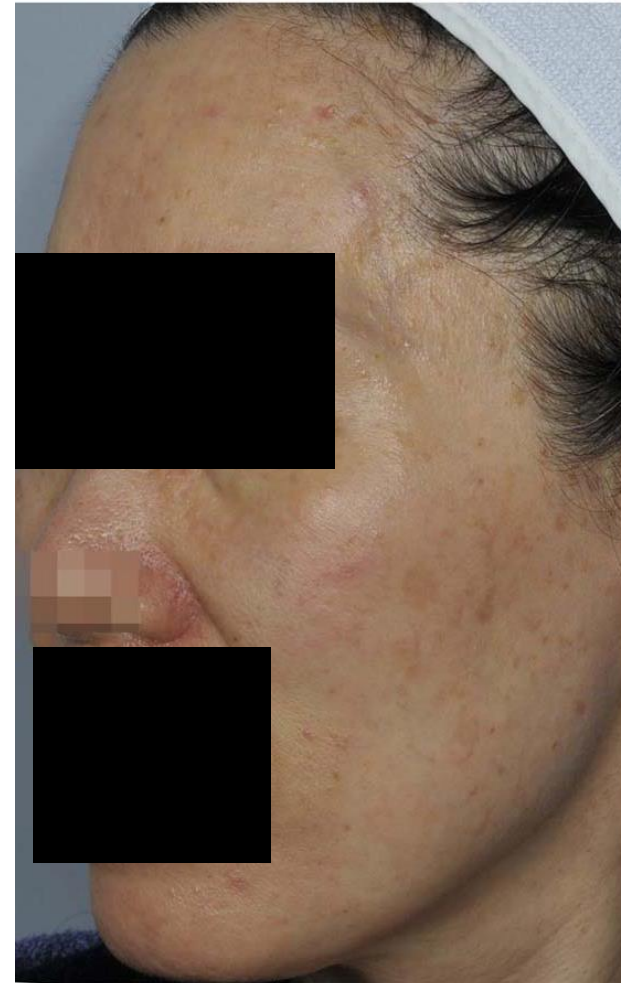

After



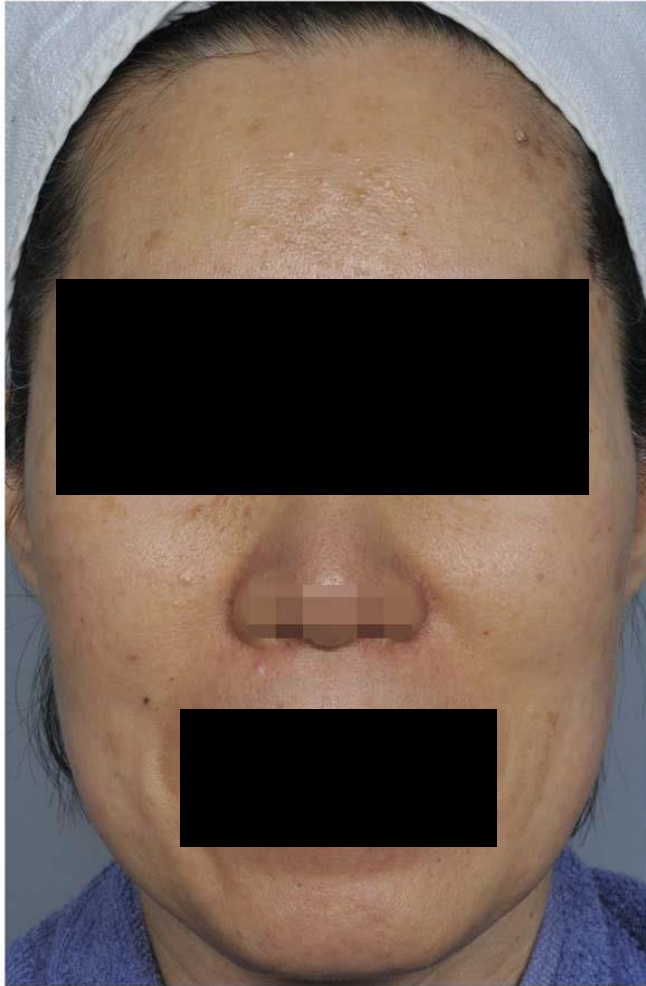

Before



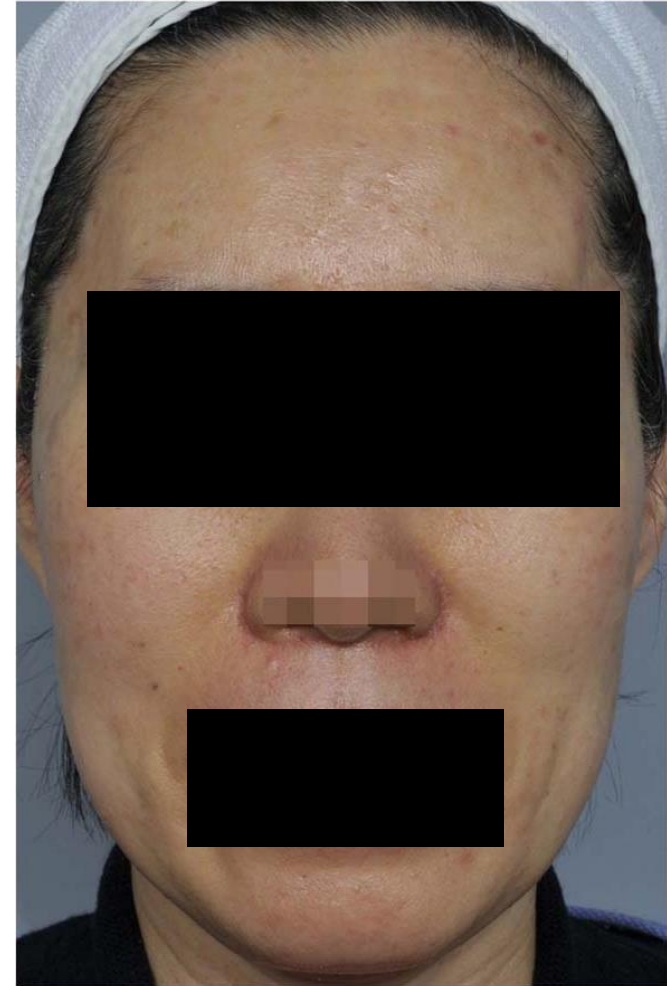

After



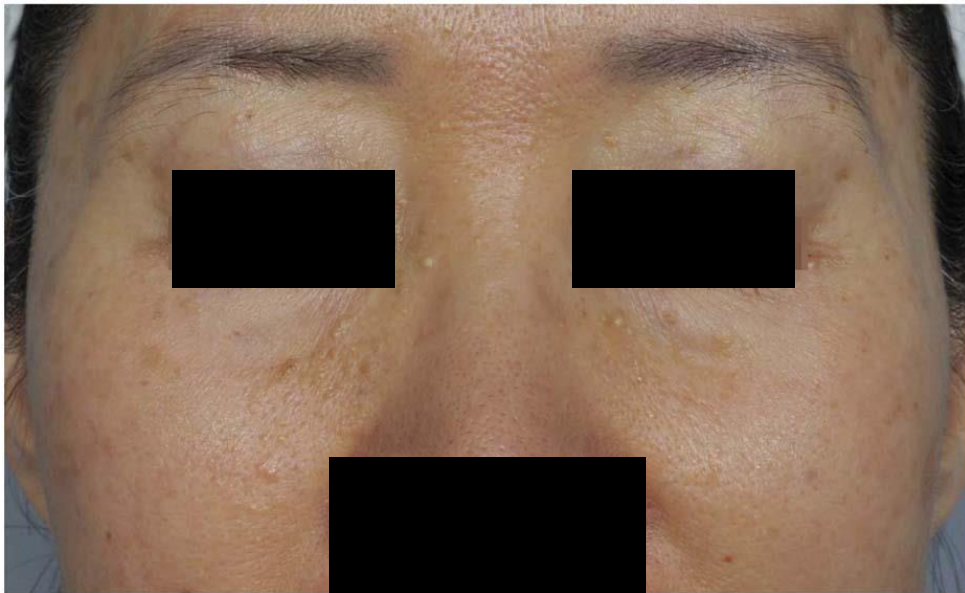

Before



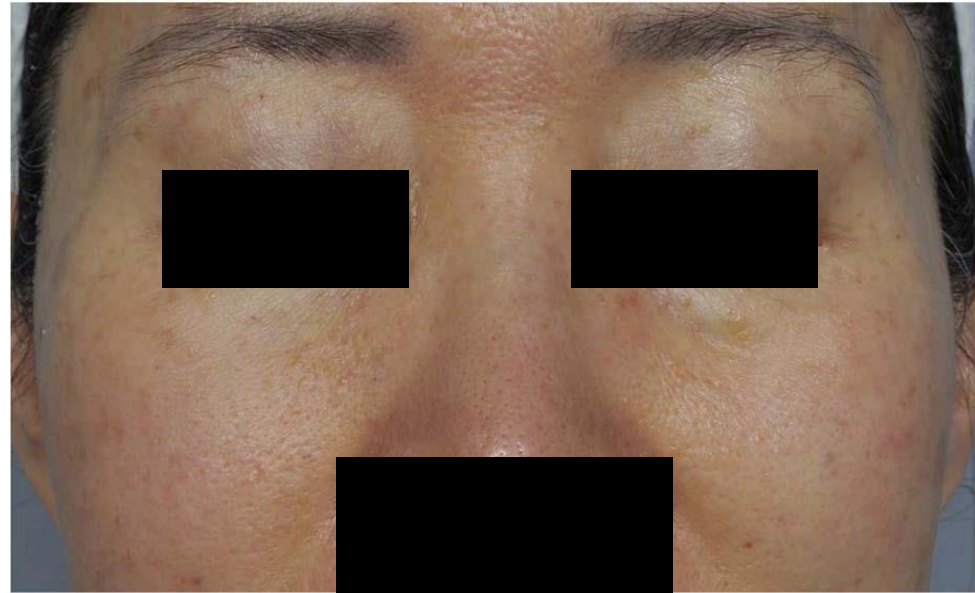

After



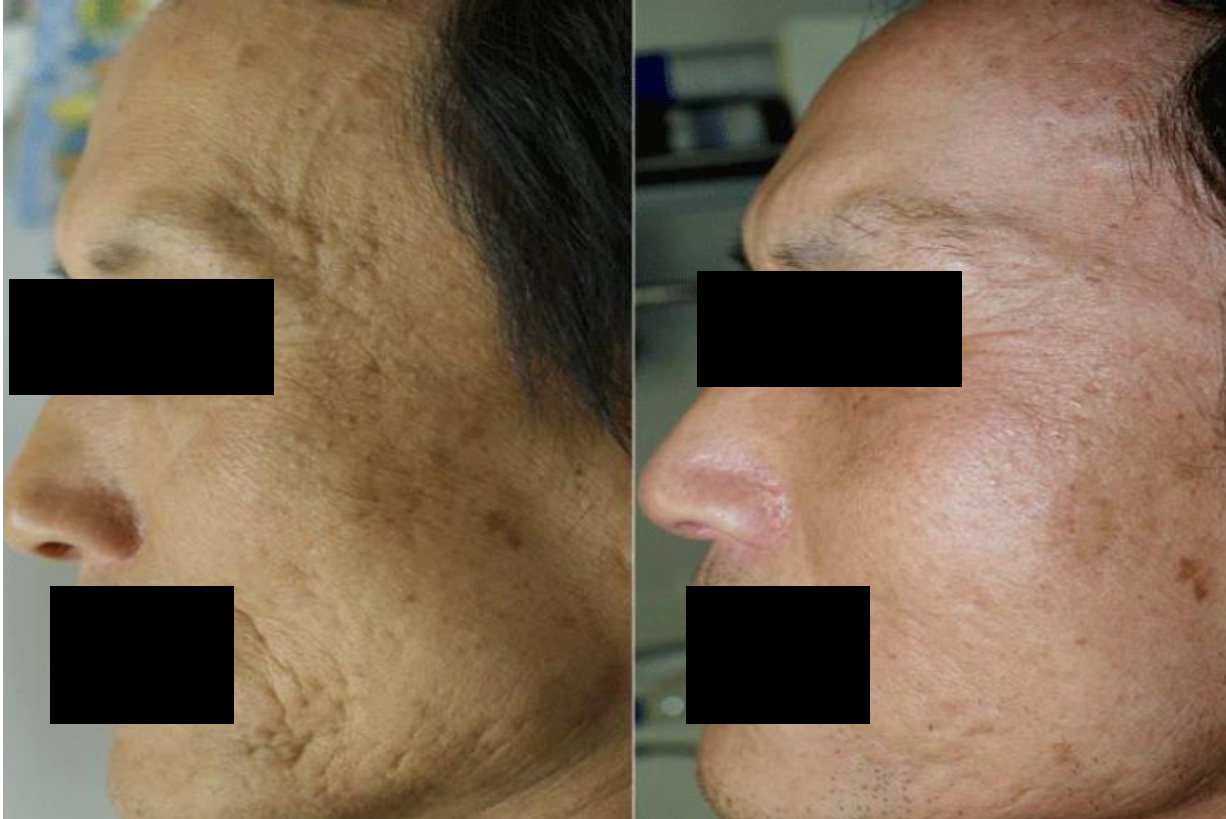

Before

After

LOTUS III

Before & After Photos

Scars

Depressed Scar



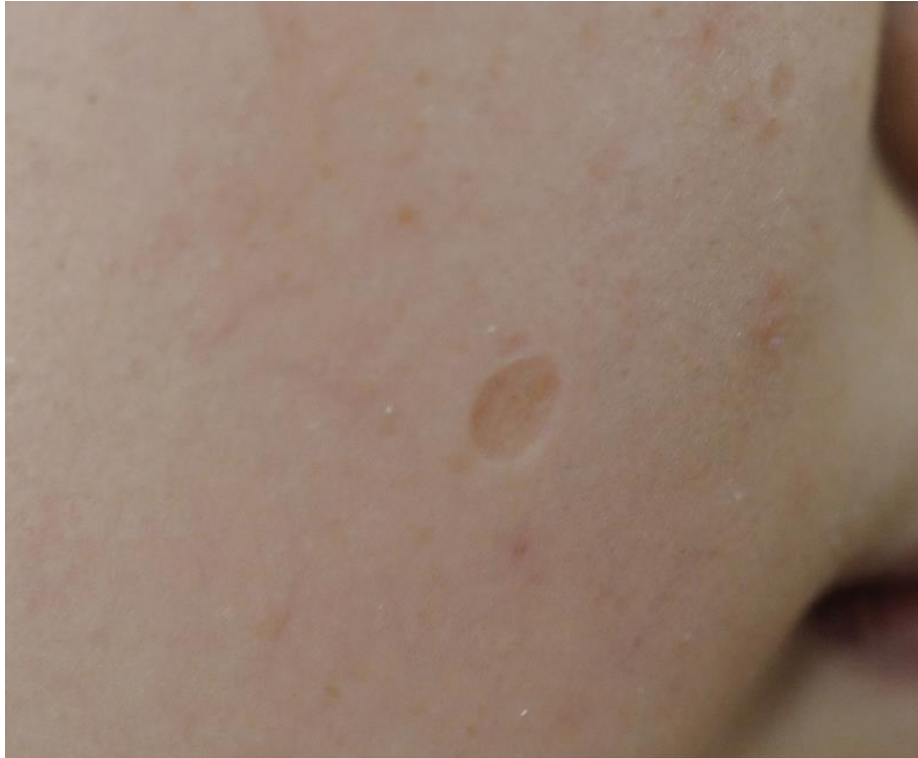

Before



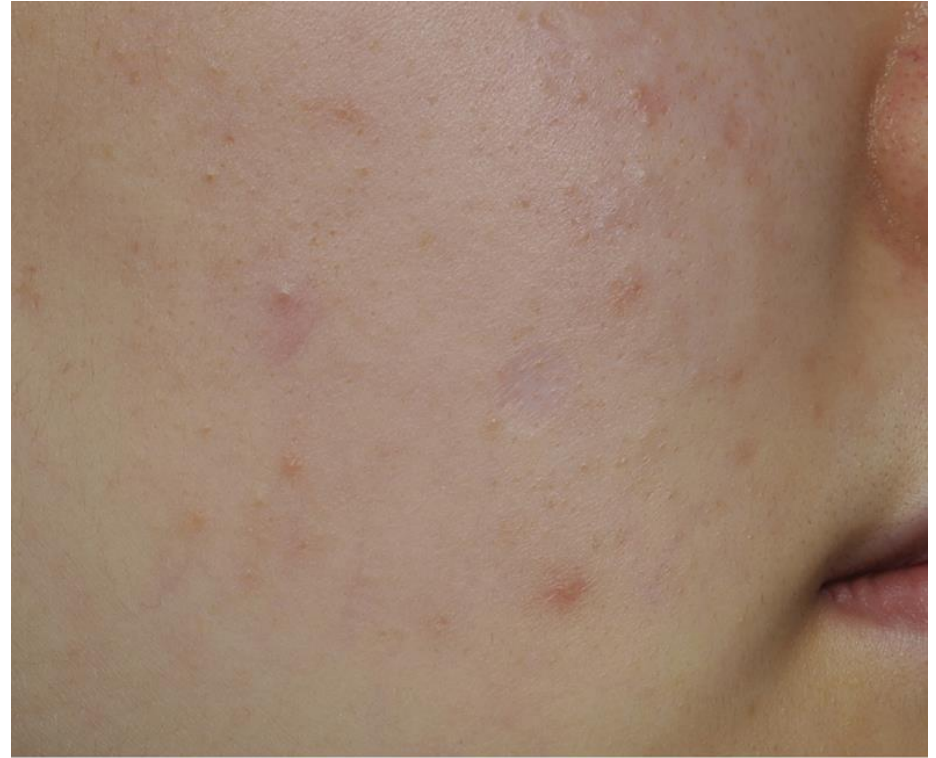

After

LOTUS III

Before & After Photos

Scars

Acne Scar



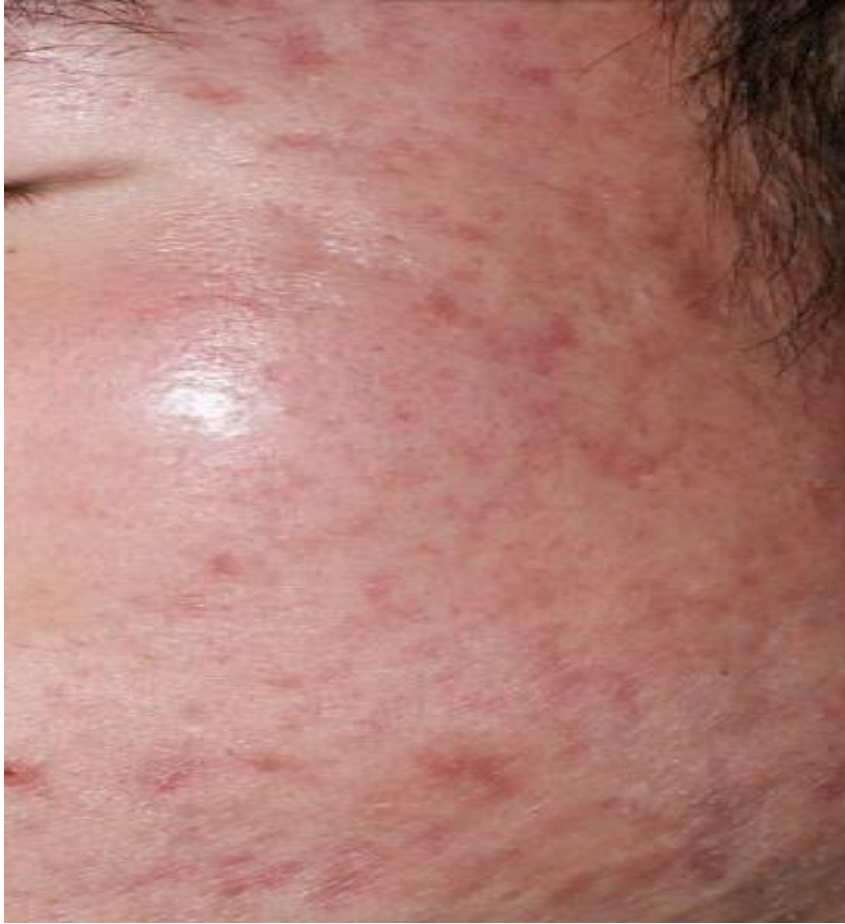

Before



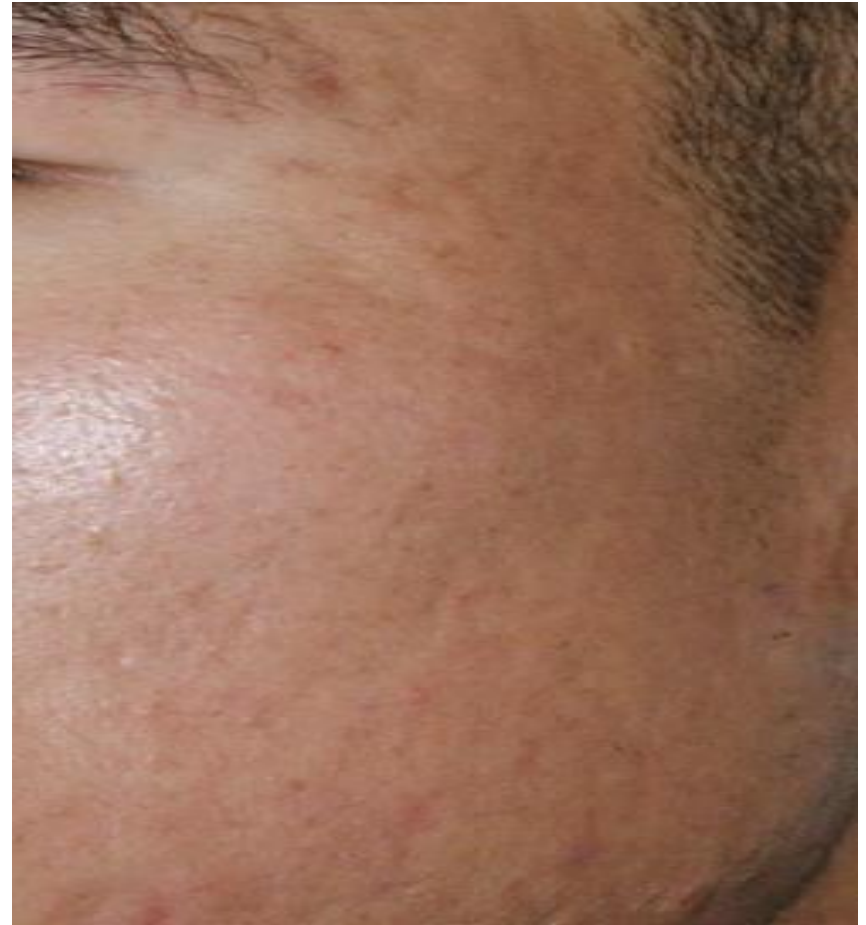

After

LOTUS III

Before & After Photos

Scars

Acne Scar



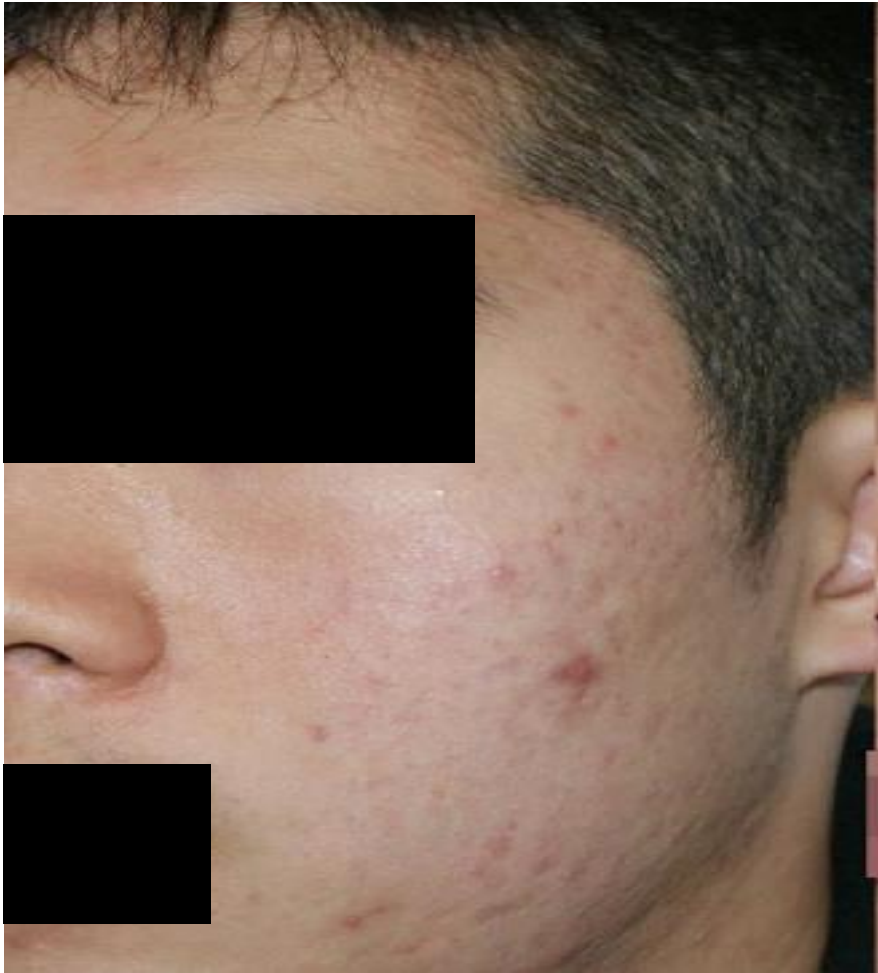

Before



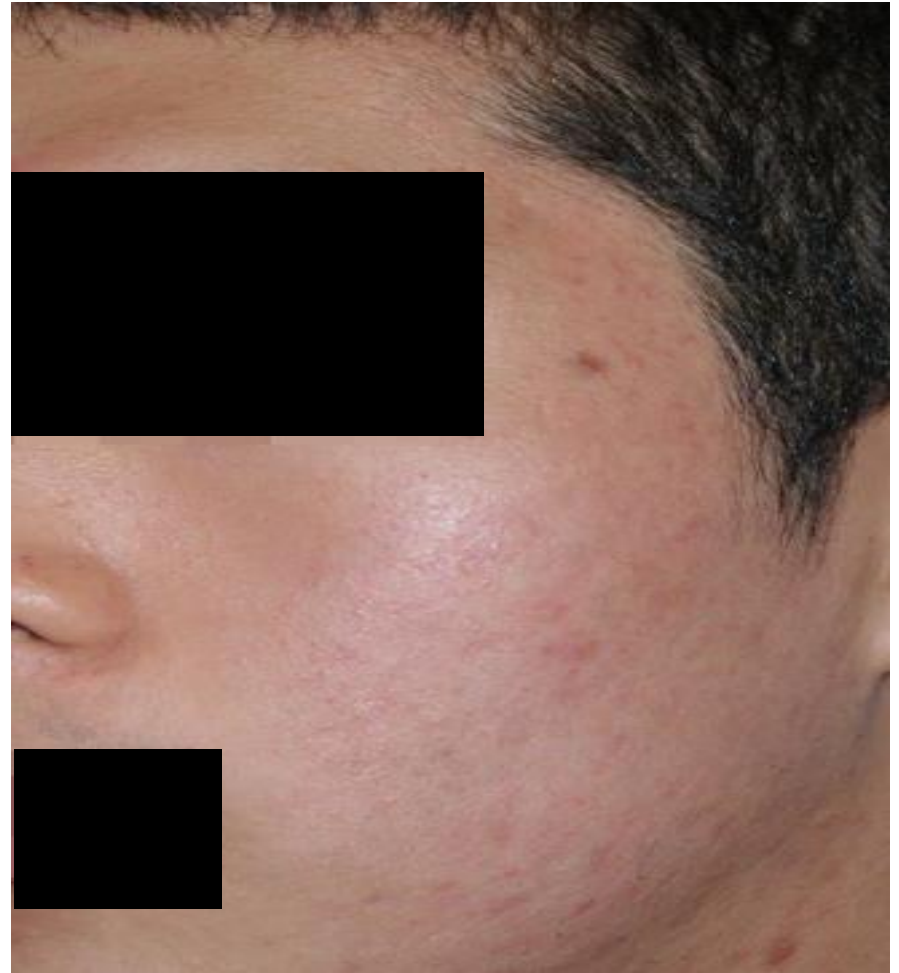

After

LOTUS III

Before & After Photos

Scars

Acne Scar



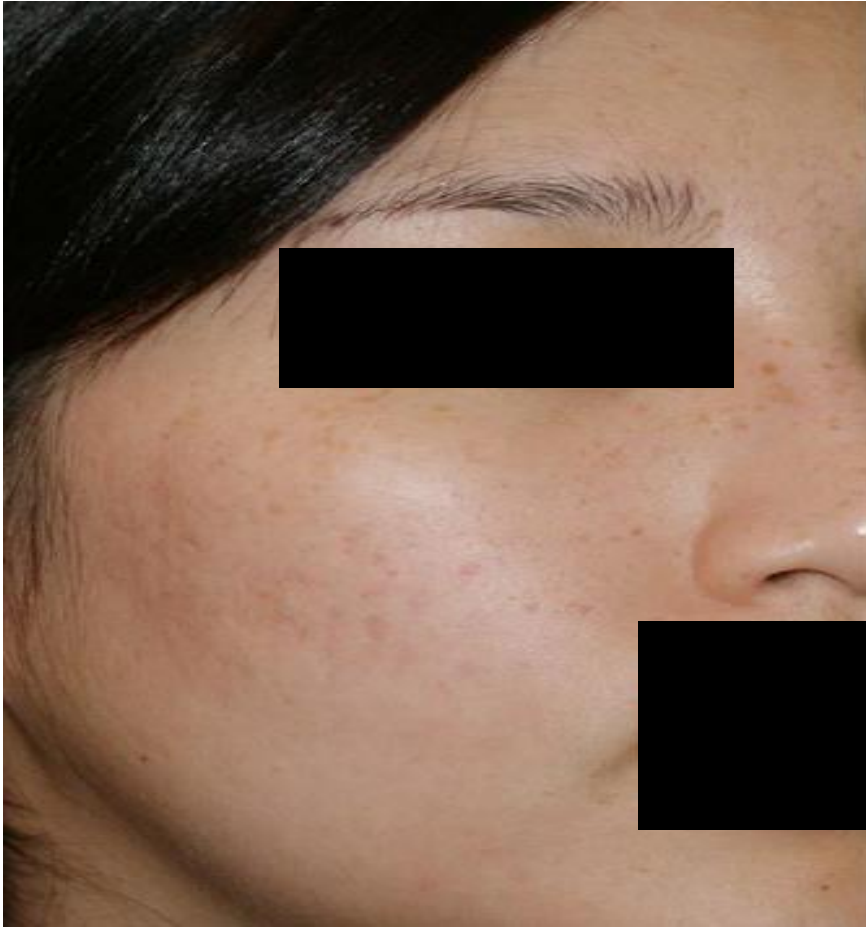

Before



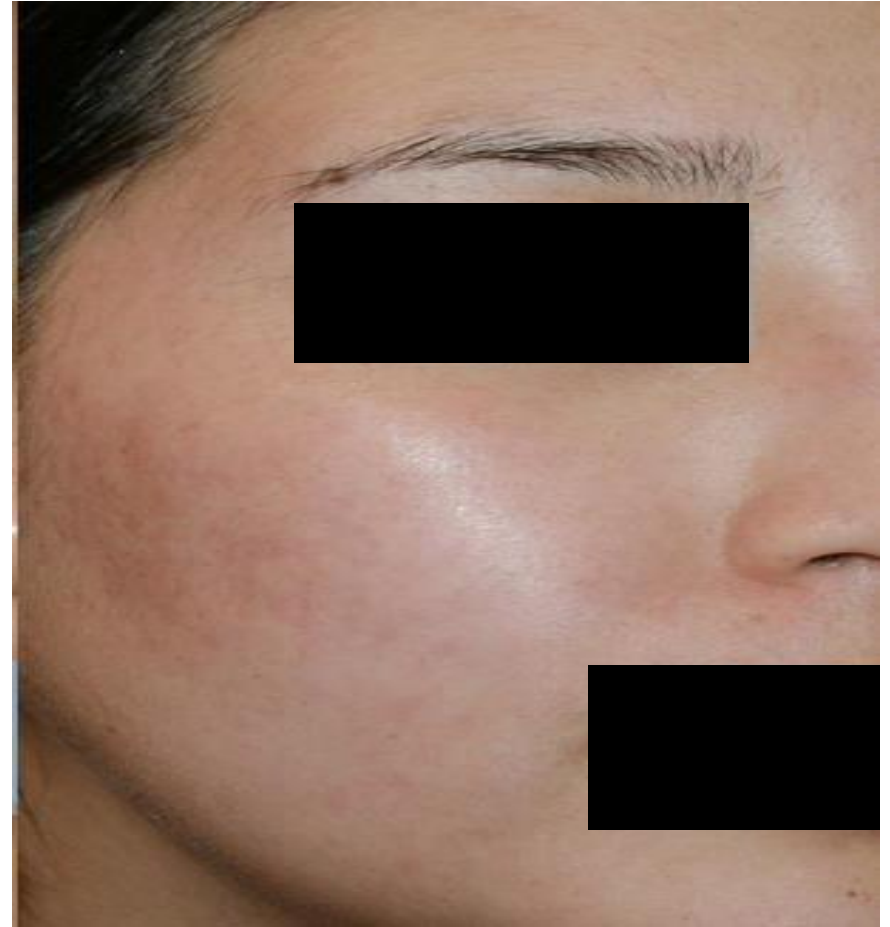

After



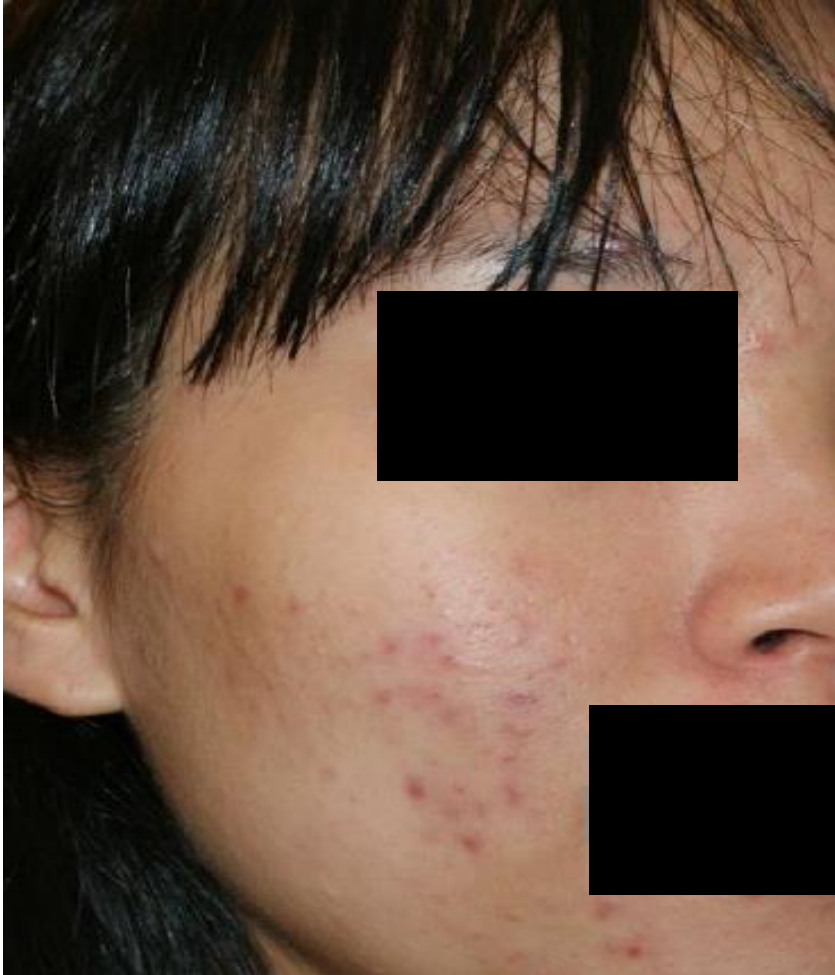

Before



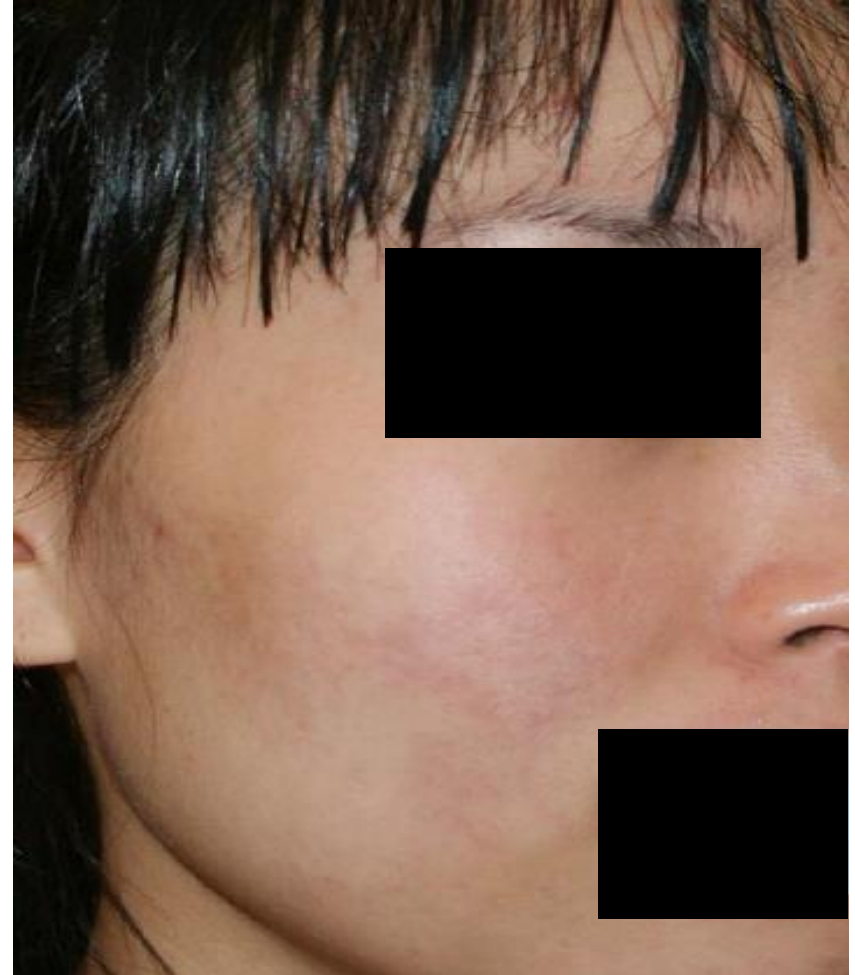

After

LOTUS III

Before & After Photos

Scars

Acne Scar



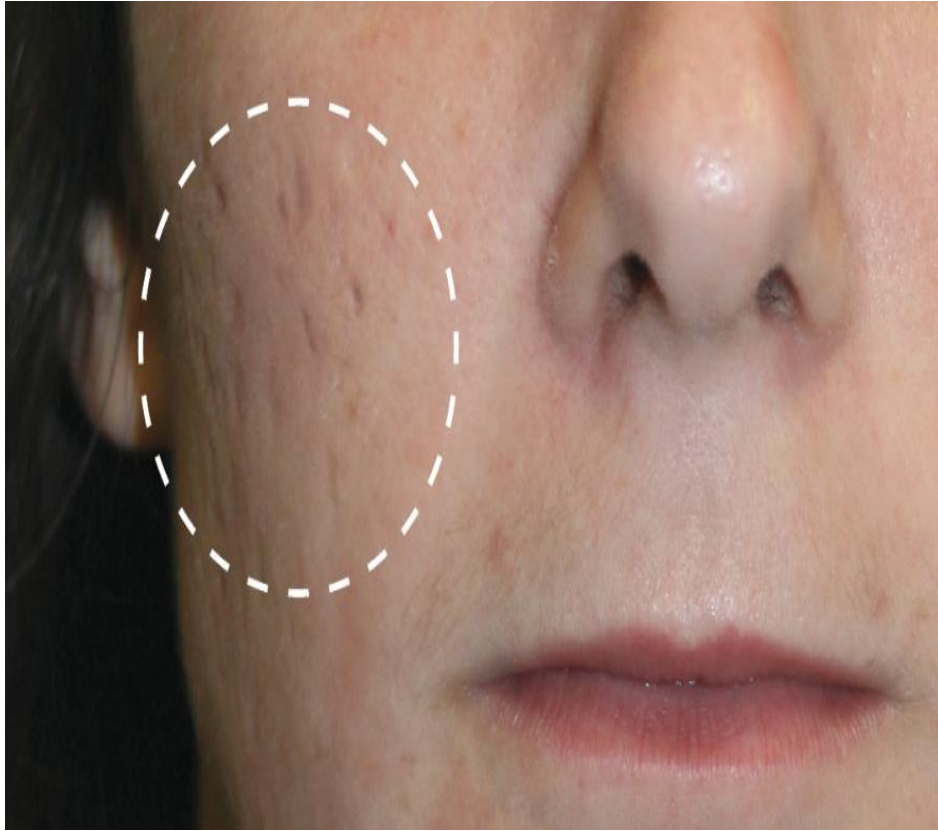

Before



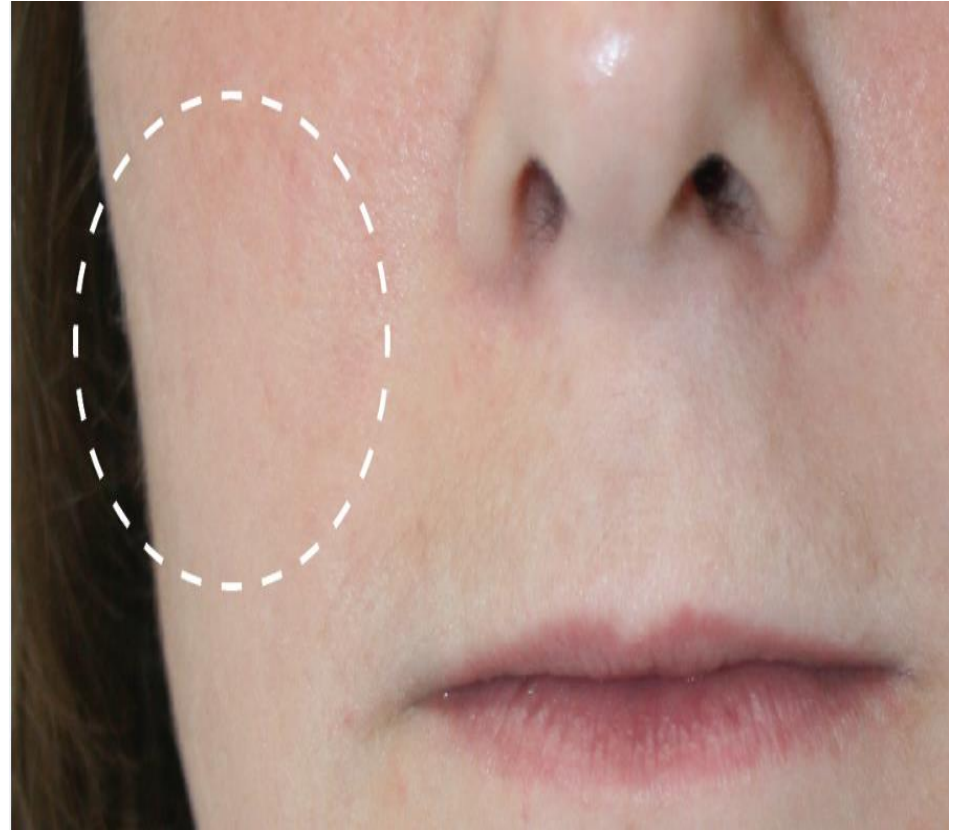

After

LOTUS III

Before & After Photos

Rejuvenation
Enlarged Pores



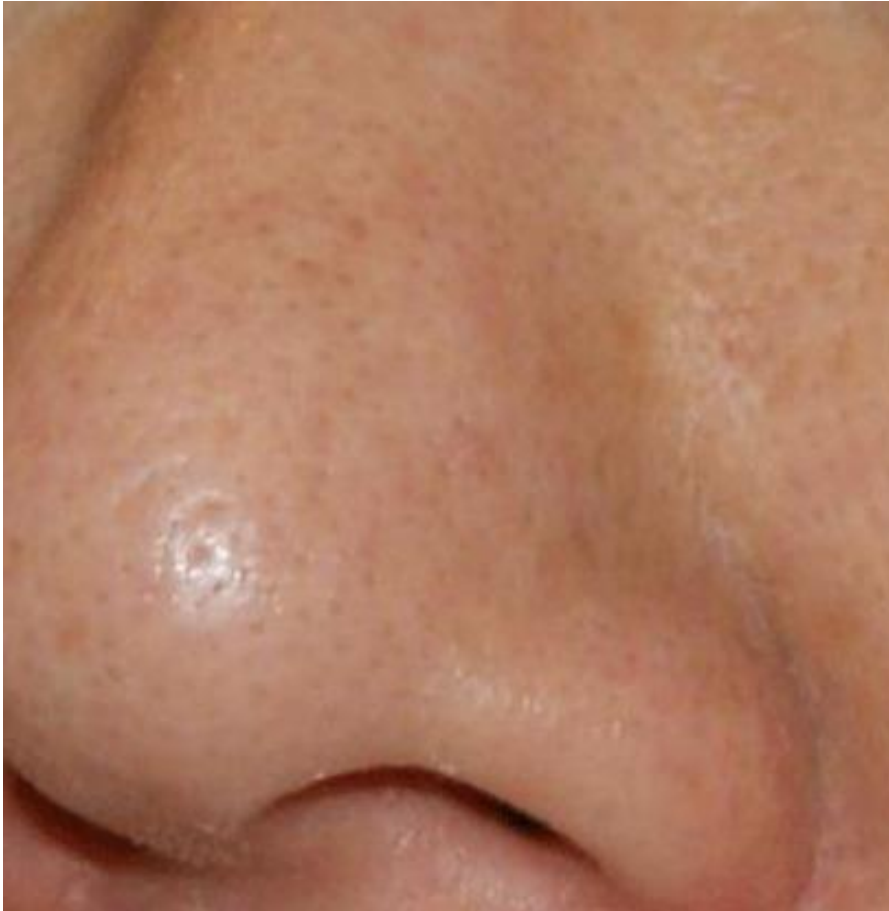

Before



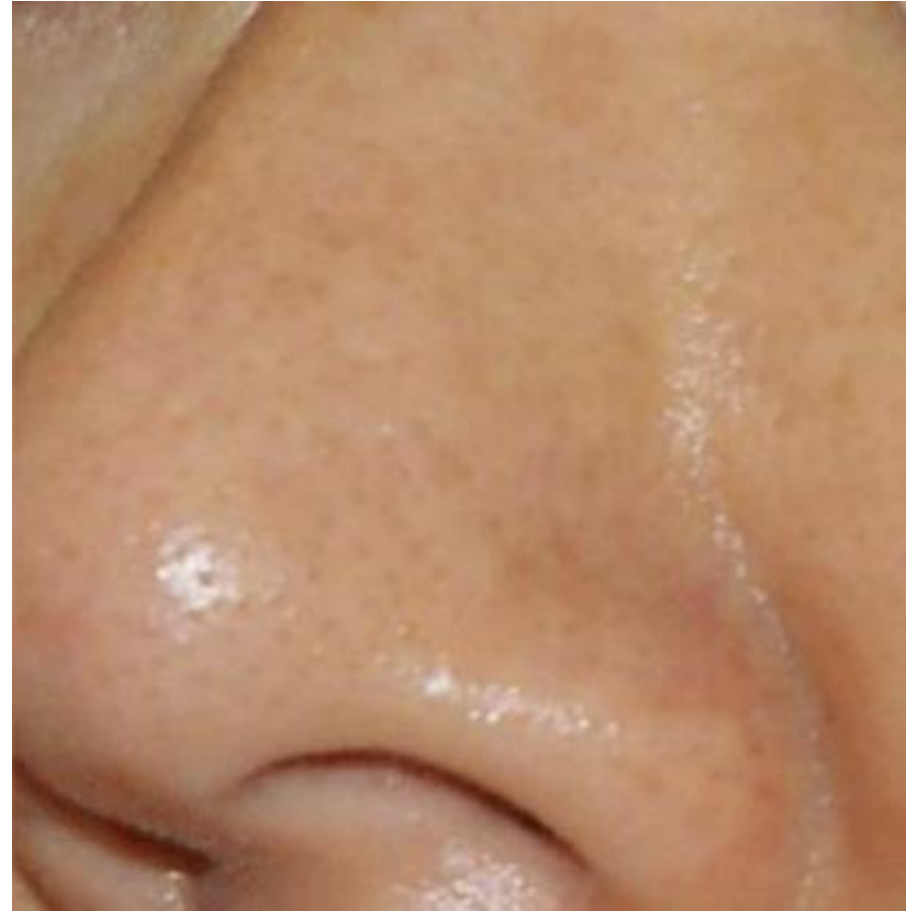

After

LOTUS III

Before & After Photos

Rejuvenation
Wrinkles



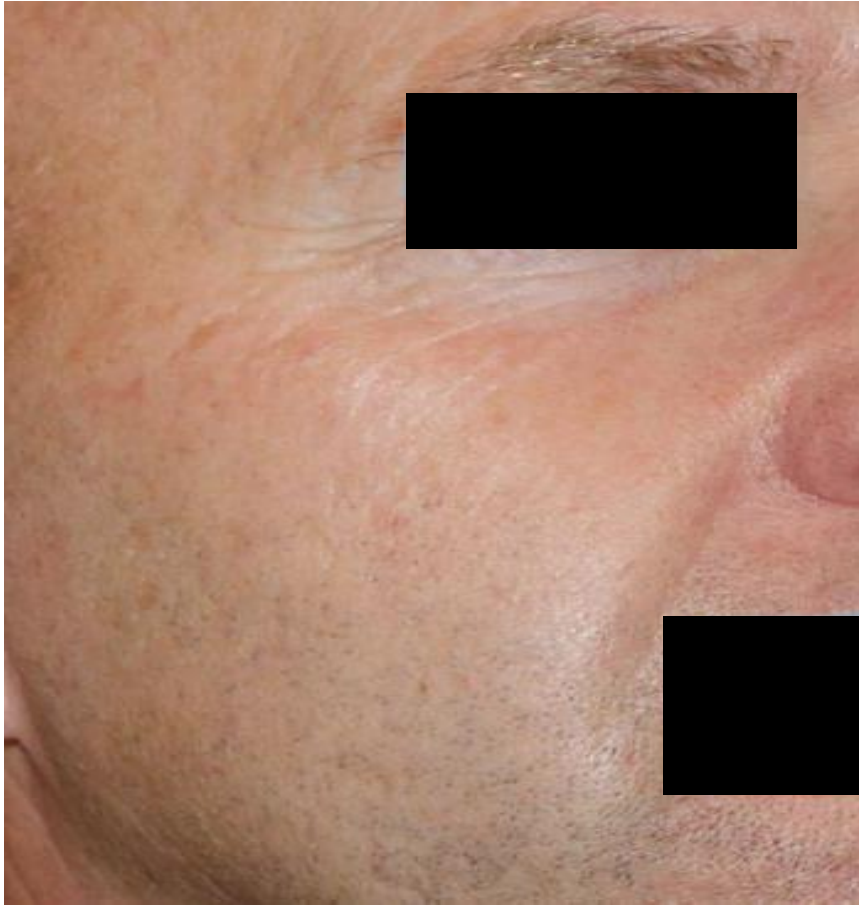

Before



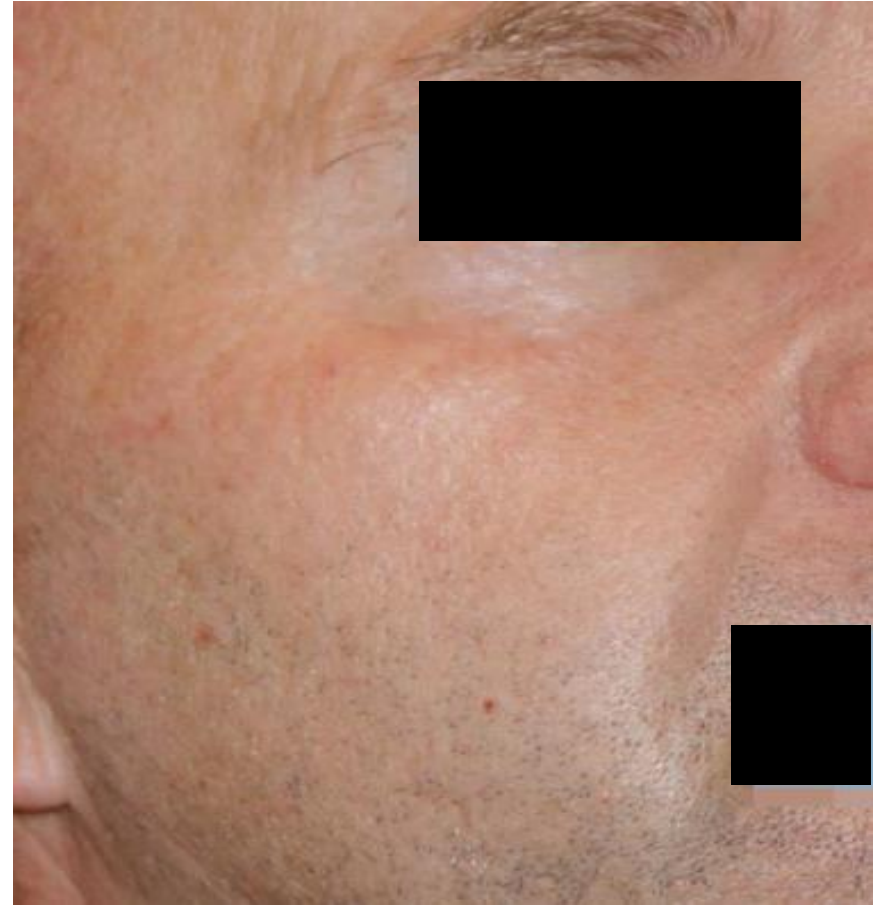

After

LOTUS III

Before & After Photos

Rejuvenation

Enlarged Pores, Rhytides, Skin Texture



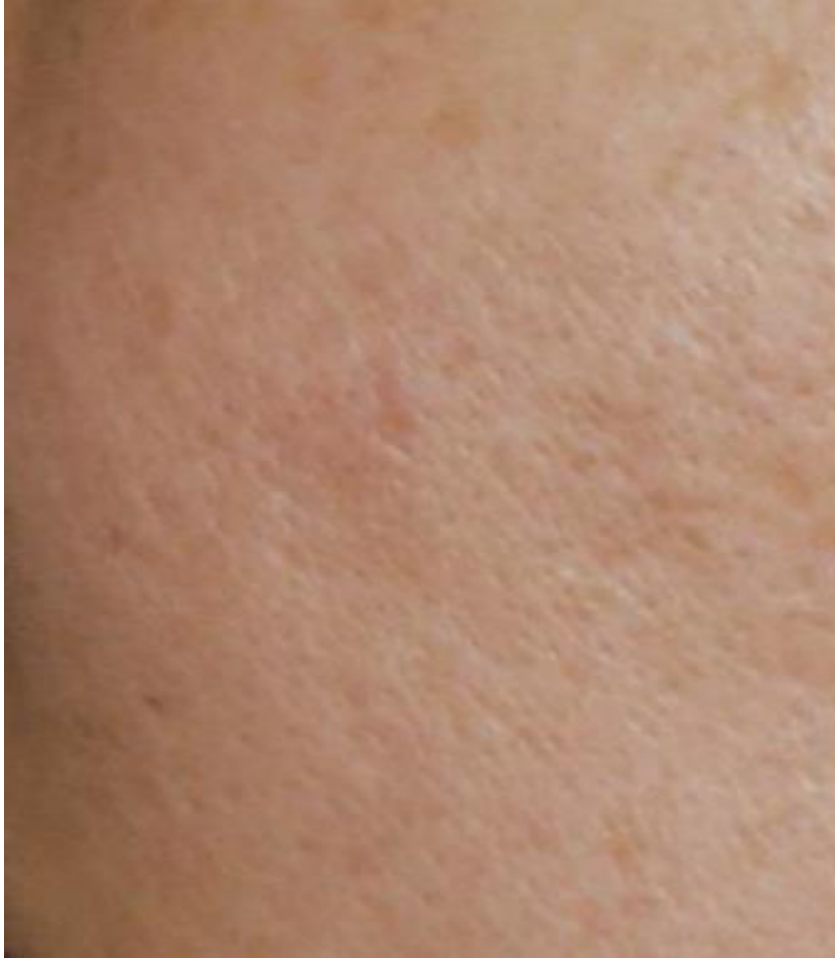

Before



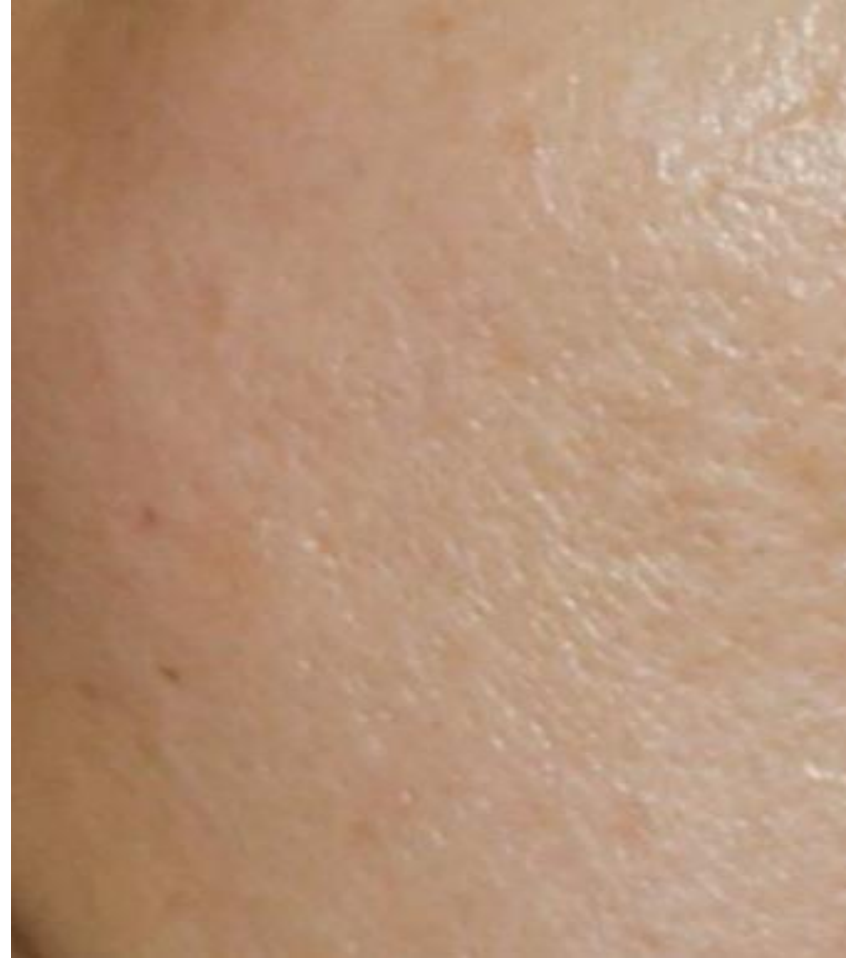

After



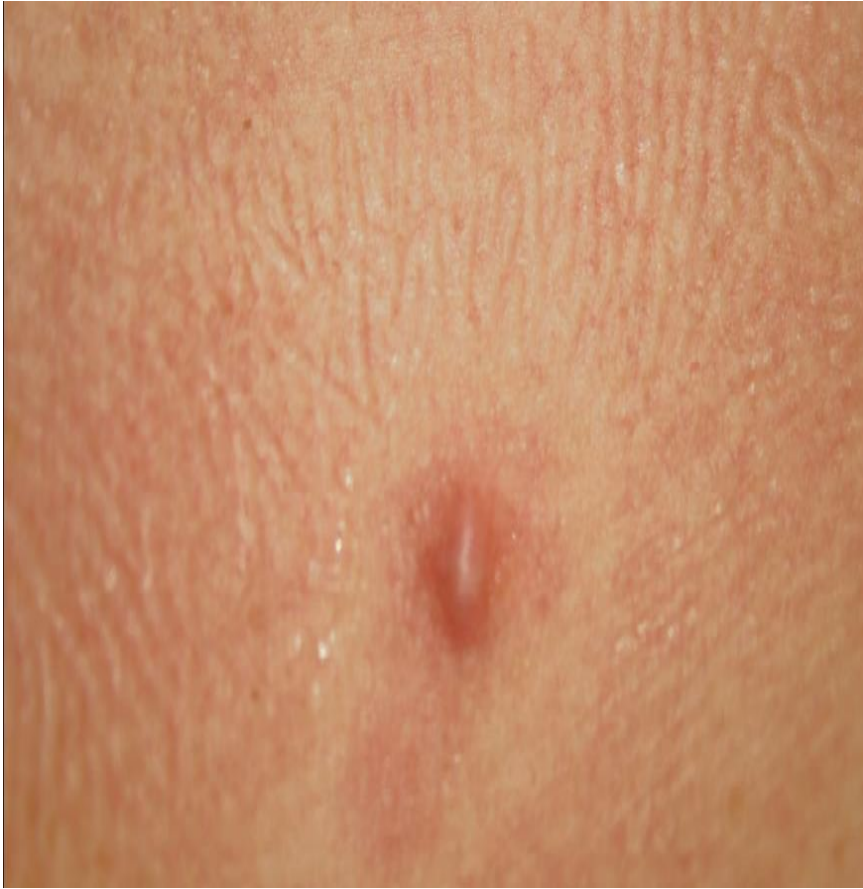

Before



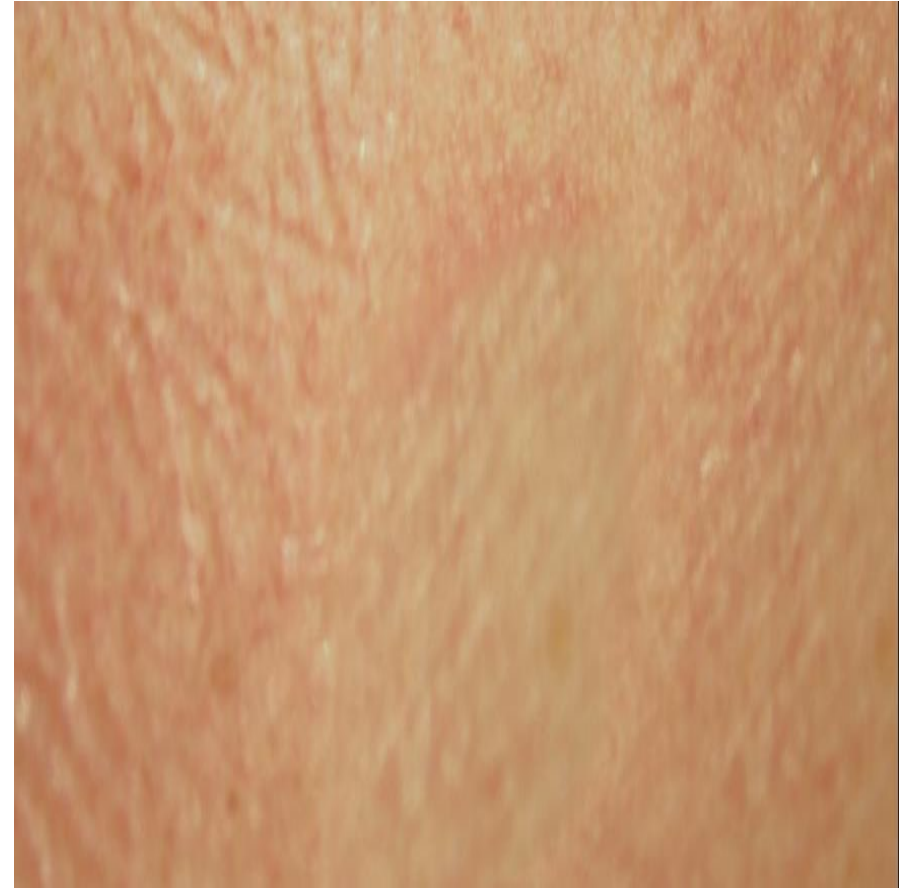

After



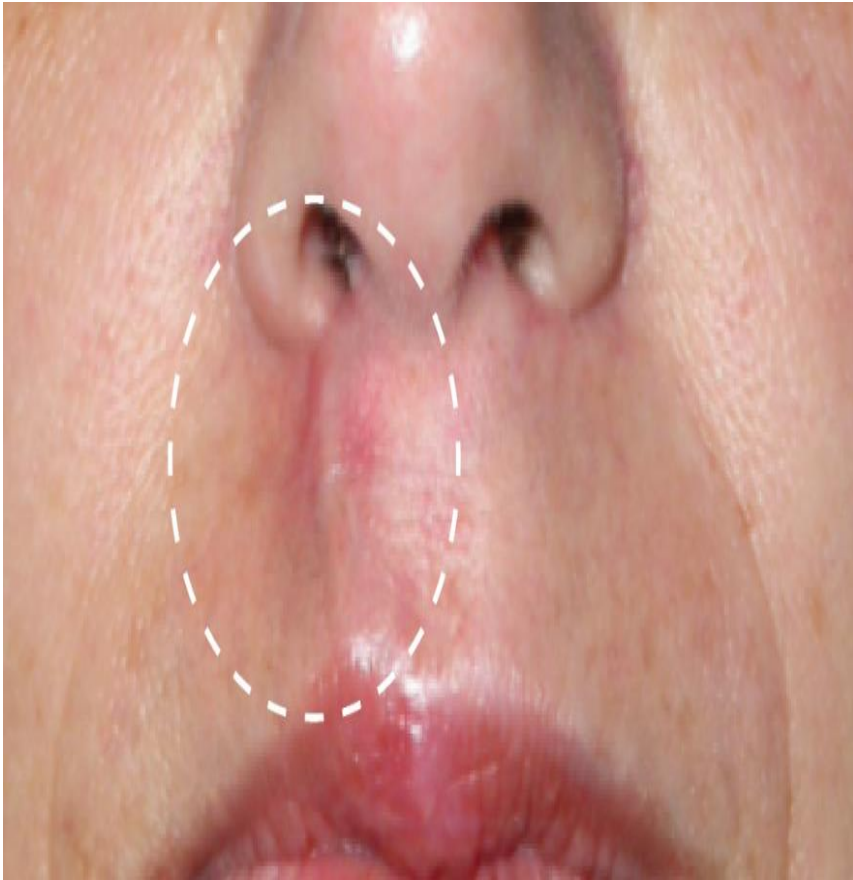

Before



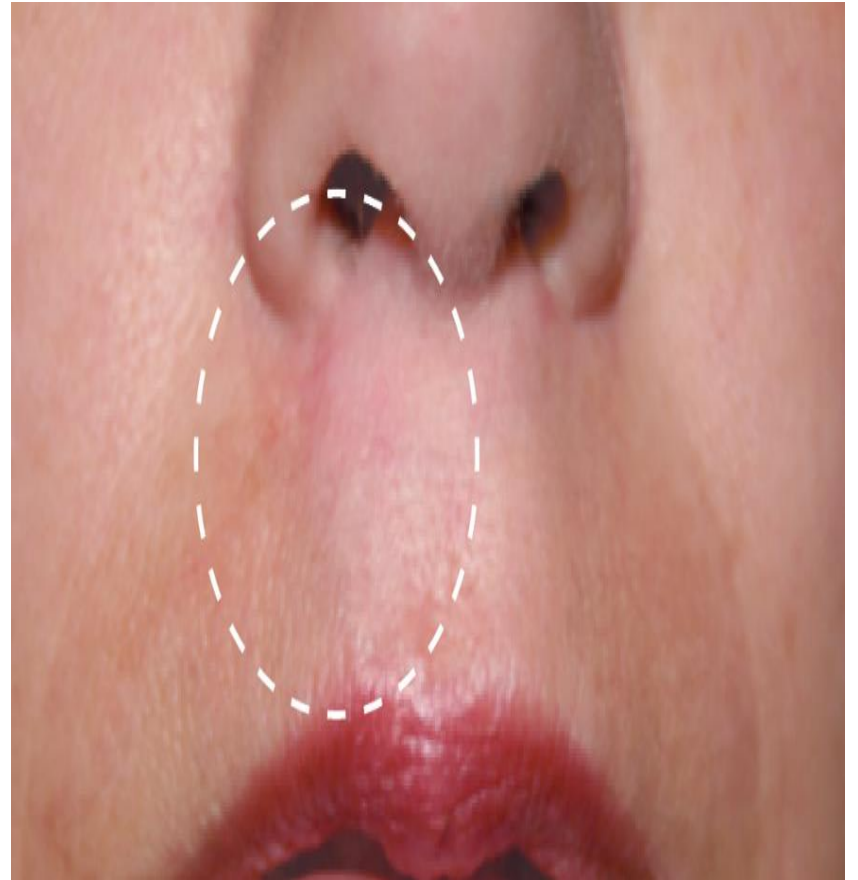

After